



SDI Review Form 1.6

Journal Name:	Ophthalmology Research: An International Journal
Manuscript Number:	Ms_OR_25632
Title of the Manuscript:	Ocular ischemic syndrome associated with primary hyperparathyroidism
Type of the Article	Case study

General guideline for Peer Review process:

This journal's peer review policy states that **NO** manuscript should be rejected only on the basis of '**lack of Novelty**', provided the manuscript is scientifically robust and technically sound.

To know the complete guideline for Peer Review process, reviewers are requested to visit this link:

(<http://www.sciencedomain.org/page.php?id=sdi-general-editorial-policy#Peer-Review-Guideline>)



SDI Review Form 1.6

PART 1: Review Comments

	Reviewer's comment	Author's comment (if agreed with reviewer, correct the manuscript and highlight that part in the manuscript. It is mandatory that authors should write his/her feedback here)
<u>Compulsory</u> REVISION comments	The English of the text is extremely poor and it should be amended by a native speaker. Though a lot of information is given in the introduction and the discussion section very few references are cited. Has the patient had MRI Angiography or cerebral angiography to show the extent of occlusion? What measures were taken to treat the occlusion as the patient has under a serious risk for cerebrovascular accident. Is there any reported cases about the various types of artery occlusions elsewhere in the body associated with hyperparathyroidism so that some extrapolations can be done.	1. In the revised Manuscript, we have corrected grammatical errors in cooperation with professional English language editing services. 2. Yes, the MRI angiography was performed in the radiology department, but vascular surgeons have decided not to perform an endarterectomy because of the large intraoperative risk. The MRI angiography findings of stenosis of the left ACI, have now been included in the revised Manuscript. The reason for the absence of these findings from the original Manuscript is that the maximum number of photos for this type of manuscript is 5. 3. In accordance with the proposal of the vascular surgeon, conservative treatment of antiplatelet therapy has been started. 4. In patients where Doppler ultrasound examinations of the abdomen and extremity arteries have been performed, no significant stenosis was found.



SDI Review Form 1.6

<u>Minor</u> REVISION comments		
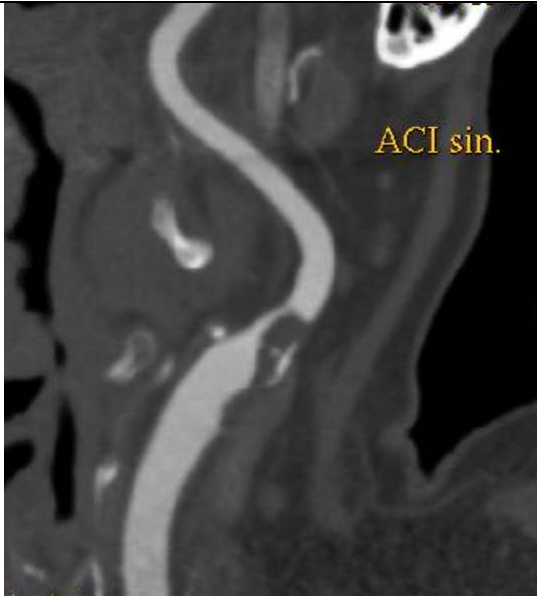

<u>Optional/General</u> comments		