

Improve kidney and liver function of duckling's received aflatoxin B₁ by using propolis extract

Abstract:

The aim of the present study was focused to see the effect of propolis as a natural product on duckling's health when exposed to aflatoxin B₁, to enhancement body weight of duckling's received feed contaminated aflatoxin B₁, to enhancement blood function and to improve kidney and liver tissues. The present study show that, birds began to show symptoms of toxicity after 2 weeks. Aflatoxin B₁ alone was found to reduce feed efficiency and poor health can cause by an imbalance of nutrients. Abnormalities symptoms were found with all ducklings received aflatoxin B₁. These birds showing slow eating, leg paralysis, slow moving as result of loss functional movement, inflammatory edema of the eyelids (affect eyes), hair loss, and changed in the color when compared with control. All ducklings fed 0.018 ng / ml aflatoxin B₁ diet had significantly ($P < 0.01$ & $P < 0.05$) lower body weight compared with the control group (Un-treated). Whereas, all ducklings received Propolis extracts plus aflatoxin B₁ were enhanced and appear comparable to the control. Propolis extract was found improve significantly ($P < 0.01$ & $P < 0.05$) all body weight gain of all ducklings in the different treatment groups. On the other hand exposure to aflatoxin B₁ can cause several damage to organ systems, increase significantly ($P < 0.01$ & $P < 0.05$) all tested biochemical parameter determined as Urea m mol/L, Creatinine mg/dl, SGPT U/L and SGOT U/L compared with un-treated control. Whereas, all ducklings received Propolis extracts plus aflatoxin B₁ were improve all these parameters. In the affected birds metabolic changes lead to enlargement of liver, kidney and spleen as well as decrease in the size of bursa of fabricus as a result, liver is greatly enlarged, yellow and friable (easily broken), fat accumulates inside the cell of liver as clear vacuoles. Data show that enlargement in kidney weight in contaminated groups. Whereas, all ducklings received Propolis extracts plus aflatoxin B₁ were improved and appear comparable to the control. Also, microscopic examination of liver and kidney tissues showing, changes of histopathological tissues with all ducklings received aflatoxin B₁. Whereas, all ducklings received Propolis extracts plus aflatoxin B₁ were improved and appear comparable to the control.

Key words: Feed, *Aspergillus flavus*, ducklings, kidney, liver, Propolis extract 

1. Introduction

Feed is the single most important input in increasing chicken and fish culture production and profits. Information about fungi associated with food and feeds is important in assessing risk of mycotoxin contamination. Feeds are frequently contaminated simultaneously by several moulds. Mould contamination of food and the environment has a potential to produce fungal toxins (mycotoxins) that are harmful to chickens, turkeys, ducks, fish etc... Information about fungi associated with food and feeds is important in assessing risk of mycotoxin contamination. According to WHO, about 25% and 40% of world's food is contaminated by mycotoxins. These toxins pose serious health concerns to animals as well as human beings [1,2]. The consumption of these mycotoxin-contaminated feedstuffs by animals leads to adverse effect on animal health and the effects are more serious in monogastric animals depending on the species and the susceptibility to toxins within the species [3]. The carryover of toxins from animal food may have severe consequences on human health. The economic impact of lowered productivity, reduced weight gain, reduced feed efficiency, damage to body organs, interference in reproduction is many times greater than that of immediate mortality and morbidity [4]. Mycotoxins in food and feedstuffs affect both the organoleptic characteristics and the nutritive value of feed, leading to risk of toxicosis. However, the biological effects of mycotoxins depend on the amount ingested by the host, the age, sex and strain of the animal, varieties of occurring toxins, time of exposure to mycotoxins, animal sensitivity and its condition. Mycotoxins can induce health problems that are specific to each toxin or suppress the immunity power of animals, favoring infections. This is the major reason for the difficulty of diagnosing mycotoxicoses [5]. Commercial feedstuffs are an important component in modern animal husbandry, but there is no information available about fungal contaminations [6]. Since feed accounts for about 50-60% of the variable costs of production, feed quality is crucial to the success of farming operations. Major problems that

may result from low quality feeds are poor appetite, slow growth, high feed conversion ratio, and low survival. These usually develop as a result of problems on quality of raw materials, feed formulation, processing technology, storage, and feed management. The most serious problems on feed quality are those involving rancidity, aflatoxin contamination, and nutrient loss [7]. Aflatoxicosis represents one of the serious disease of poultry, livestock and other animals. the cause of this disease in poultry and other food - producing animals has been attributed to the ingestion of various feeds contaminated with *Aspergillus flavus*. This toxegenic fungus is known to produce a group of extremely toxic metabolites, of which aflatoxin B₁ (AFB₁) is most potent. Avian species especially chickens; gosling, duckling and turkey poults are most susceptible to AFB₁ toxicity. The incidence of hepatocellular tumours. Particularly in duckling, is considered to be one of the serious consequences of aflatoxicosis [8]. Propolis is a resinous substance collected by worker bees (*Apis mellifera*) from the bark of trees and leaves of plants. Propolis shows a complex chemical composition. Propolis shows pharmacological activities, such as antifungal, antibacterial, anticancer and anti-inflammatory to name a few, among other activities, have attracted the researchers' interest [9,10,11].

Because aflatoxigenic fungi and aflatoxins are the most spread, most dangerous and the most effects on health and economics, the aim of the present study was focused to see the effect of propolis as a natural product on duckling's health when exposed to aflatoxin B₁, to enhancement body weight of duckling's received feed contaminated aflatoxin B₁, to enhancement blood function and to improve kidney and liver tissues.

2. Materials and Methods

2.1 Fungal producing toxin

Aspergillus flavus was propagated as pure culture in 100 ml yeast extract sucrose (YES) broth containing 2% yeast extract and 20% sucrose / liter distilled water according to [12]. One disc 5mm of *A. flavus* was inoculated into each flask (250ml) having 100ml of sterile Y.E.S with 2, 5, 10 and 20% of 'methanol extract of propolis' (MEP). Other flask free 'methanol extract of propolis' (MEP) was used as control. Three replicates for each treatment. All treatments were incubated at 26±2 °C. in the dark for 14 days.

2.2 Preparation of Propolis Extract

The hand-collected propolis was stored in a brown bottle and away from exposure to light until further processing. Propolis extracts was prepared as described by [13], propolis was prepared by adding 100 g of the collected propolis to 900 mL of 70% methanol to give 10% methanolic extract of propolis (MEP) which extracted and heating for evaporating methanol (at 50 °C for 5 hours) and agitating. Water was then added. To optimize purification, centrifugation at high speeds was proposed. All Samples were centrifuged for 25 minutes. The supernatant was stored overnight at ambient temperatures. The supernatant was further filtered through filter paper (Whatman no. 1) and stored at ambient temperatures in a bottle according to [14]. The final solution was termed 'methanol extract of propolis' (MEP) to produce a final solution from various propolis samples [15]. kept at 4 °C in dark storage until use.

2.3 AFB₁-Contaminated feed and propolis treatments

Upon analysis, the AFB₁-contaminated feed contained the following aflatoxins 0.018 µg/ml of AFB₁ with 2, 5, 10 and 20% of 'methanol extract of propolis' (MEP). AFB₁ was under the detection limit [16].

2.4 The Toxicity of aflatoxins and its control

2.4.1 Experimental design, Birds, toxicity of *Aspergillus flavus* toxins on body weight and its improved

A total of 24 ducklings (7-day-old av. 417 g) (mixed sex) were purchased from Fac. of Veterinary Med, Benha Univ. Ducks were weighed and randomly allotted to 6 dietary treatments. The experimental groups were described in Table (1) according to [17]. The experimental diets were formulated based on the [18] recommendations for 2 wk duck starter diets standard. Ducks were housed on a commercial farm. The

temperature was maintained at 34°C to the end of the experiment. Overhead light was provided continuously for the entire period of the experiment. Ducklings were randomly divided into 6 treatment groups of ducks and there were 4 replicates for each treatment, then treated for two weeks and fed according to the indicated experimental diets as follows: group 1, received Basal Diets (BD) plus 0.018 ng / ml AFB₁ plus 2% of propolis' (MEP); group 2, treated orally with BD + 0.018 ng / ml AFB₁ +5% of MEP; group 3, treated orally with BD + 0.018 ng / ml AFB₁ +10% of MEP; group 4, received BD + 0.018 ng / ml AFB₁ +20% of MEP; group 5, treated orally with BD + 0.018 ng / ml AFB₁ (as a positive control); group 6, control which received Basal Diets (BD) free from AFB₁ (as a negative control). The ducklings were raised in battery cages, and warm air was used for brooding ducklings during the trial period. The ducks were observed daily for signs of toxicity. Body weights (BW) were recorded at zero time, and at the end of the feeding experiment after 2 weeks of the experimental period. Determination of ADG, ADFI, FCR, and growth uniformity, which was expressed as CV of BW. Mortalities and health status were observed and recorded daily throughout the entire experimental period as described by [19].



Table 1: Description of the experimental groups

| Experimental group | Details |
|--------------------|--|
| G1 | Basal Diets (BD) + 0.018 ng / ml AFB ₁ +2% of propolis' (MEP) |
| G2 | BD + 0.018 ng / ml AFB ₁ +5% of MEP |
| G3 | BD + 0.018 ng / ml AFB ₁ +10% of MEP |
| G4 | BD + 0.018 ng / ml AFB ₁ +20% of MEP |
| G5 | BD + 0.018 ng / ml AFB ₁ (as a positive control) free MEP |
| G6 | Basal Diets (BD) free from AFB ₁ (as a negative control) |

2.4.2 Blood samples

At the end of the experiment birds were fasted for 12 h. (All ducks were not fed on the day of the sacrifice). After the experimental period (14 days), a 5-mL blood sample was collected from a jugular vein in a test tube without anticoagulant (using 1 ml syringes) for biochemical analysis. Blood samples were incubated at 37°C for 2 h, centrifuged at 1,500 × g for 10 min, and serum was separated and stored in 1.5-mL centrifuge tubes at -20°C until analysis. Blood samples were stored frozen at -20°C. Blood samples obtained from treated and untreated ducklings were analysis according to [19].

2.4.2 Biochemical studied (Serum analysis)

All the biochemical determinations were carried out using commercial kits according to the kits manufactures unless explained as follow:-

2.4.2.1 Determination of Urea

Determination of urea level in serum by using the enzymatic colorimetric method of [20] by using kit obtained from BioMérieux SA (France).

2.4.2.2 Determination of Creatinine

Creatinine was determined in serum using commercial kits purchased from Stanbio Laboratory, Inc. (San Antonio, Texas, USA) according to the methods of [21].

2.5 Histopathological studies

After bleeding, birds were killed by cervical dislocation for organ weight calculation, including liver and kidney, and their relative weights were calculated as (organ weight/ live weight) \times 100 [19]. Livers and Kidney specimens from all ducks were dissected immediately after death, and fixed in 10% neutral-buffered formal saline for 72 h. All the specimens were washed in tap water for half an hour and then dehydrated in ascending grades of alcohol, cleared in xylene and embedded in paraffin. Serial sections of 6 μ m thick were cut and stained with Haematoxylin and eosin for histopathological investigation according to [22,23] then, examined by light microscopy [22,23,24]. Images were captured and processed using Adobe Photoshop version 8.0.

2.6. Statistical analysis: Obtained data were subjected to statistical analysis of variance according to [25], and means separation were done according to [26].

3. Results and Discussion

3.1 Enhancement of duckling health received aflatoxin B1

The present study show that, control group (free aflatoxin B₁) was in normal ducklings (Healthy) as showing in Fig. (1.a). Abnormalities symptoms were found with all ducklings received aflatoxin B₁. It can reduce feed consumption with respect to nutritional aspects; poor health can be caused by an imbalance of nutrients either by deficiency or by excess. Data also show that, aflatoxin B₁ alone was found to reduce feed efficiency and poor health can be caused by an imbalance of nutrients either by deficiency. All ducklings fed 0.018 ng/100g feed aflatoxin B1 diet had lower body weight compared with the control group (Un-treated). The birds began to show symptoms of toxicity after 2 weeks, external examination of these birds showing birds hazed together indicating abnormal behavior, slow eating, slow moving (slow movement), loss of functional movement, hair loss and changed in the color when compared with control Fig. (1.a&b.). [27] found that Affected ducklings displayed a delay in development, hyperkeratosis of the cornea and the oral mucosa, malformation and bone fragility, leg paralysis, inflammatory edema of the eyelids, dermatitis, and scarce feathering. The ducklings suffered massive a vitaminosis and deficiency in calcium, phosphorus and manganese absorption. [27,28] stated that in the field, animals experiencing a mycotoxicosis may exhibit a few or many of a variety of symptoms, including: digestive disorders, reduced feed consumption, un-thriftiness, rough hair coat or abnormal feathering, undernourished appearance, low production, poor production efficiency, impaired reproduction and/or a mixed infectious disease profile. Mycotoxins can increase incidence of disease and reduce production efficiency. Some of the symptoms observed with a mycotoxicosis may therefore be secondary, resulting from an opportunistic disease, present because of mycotoxin-induced immune suppression. Immunotoxic effects of mycotoxins are reviewed. [29] concluded that, the toxegenic *Aspergillus flavus* fungus is known to produce a group of extremely toxic metabolites, of which aflatoxin B₁ (AFB₁) is most potent. Avian species especially chickens; gosling, duckling and turkey poults are most susceptible to AFB₁ toxicity. The incidence of hepatocellular tumors. Particularly in duckling, is considered to be one of the serious consequences of aflatoxicosis. [19] found that bill color of ducks receiving contaminated corn was discolored in contrast to the yellow color of the ducks receiving uncontaminated corn. [30] concluded that, moulds are capable of reducing the nutritional value of feedstuff as well as elaborating several mycotoxins. Mycotoxin-contaminated feed has adverse effects on animal health and productivity. Regarding nutritional quality, lipids, proteins, and minerals are of essential importance for the proper development and growth of farm animals. [31] stated that, *Aspergillus* causes different forms of aspergillosis. The most common form of *aspergillus* mold infection is brooder pneumonia, a lung and air-sac disease of chicks. less – common forms of aspergillosis affect eyes, skin, brain, or bones. Chicks affected by brooder pneumonia gasp, lose their appetite ,and look sleepy. The disease doesn't spread from chick to chick, but the mold can infect many chicks in a group at once, and up to half may die from the infection.



Fig. 1a Control duckling group showing normal symptoms of ducklings (Healthy);

Fig. 1b Duckling with serious aflatoxicosis problem, Aflatoxin B₁ alone showing abnormality symptoms, slow moving and was found to decrease the size and body weight gain (weight loss), leg abnormalities (leg weakness) and lethargy, appearance are common symptoms of aflatoxin poisoning.

3.2 Improve body weight gain of duckling exposed aflatoxin B₁

Effect of aflatoxin B₁ produced by *Aspergillus flavus* and detoxification of their effects by using a natural product as Propolis extract on feed intake and changes in body weight gain of ducklings in the different treatment groups were recorded in **Table (2)**. The presented data show that, aflatoxin B₁ alone was found to reduce feed efficiency and poor health can be caused by an imbalance of nutrients either by deficiency. All ducklings fed 0.018 ng /100g aflatoxin B₁ diet had significantly ($P < 0.01$ & $P < 0.05$) lower body weight compared with the control group (Un-treated). Visual examination revealed that bill color of duckling receiving 0.018 ng/100g aflatoxin B₁ contaminated diet was discolored. Whereas, all ducklings received Propolis extracts in combination plus aflatoxin B₁ were improved and appeared comparable to the control. Propolis extract was found significantly ($P < 0.01$ & $P < 0.05$) improve all body weight gain of all ducklings in the different treatment groups. Also, data show that significantly ($P < 0.01$ & $P < 0.05$) enhanced body weight gain of all ducklings with increasing the concentration of Propolis extract. The average of body weight gain in control group was 770 g then decreased to 631 g which lost 139 g equal 18.1 reduction percent with the first group which received feed contaminated *A. flavus* toxin (aflatoxin B₁) and 2% Propolis. While ducklings of the second group which received feed contaminated with *A. flavus* toxin (aflatoxin B₁) and 5% Propolis lost 114 g equal 19.1 % reduction. Group 3 was found to reduce from 770 g to 671 g which lost 99 g equal 12.9% reduction when treated with 10% Propolis extract, group 4 lost 87 g and gave 11.3% reduction when treated with 20% Propolis extract. Group 5 free Propolis extract which received feed contaminated with *A. flavus* toxin (aflatoxin B₁ only) was found to decrease from 770 g to 500 g and gave 95.59% reduction. [32] said the economic impact of lowered productivity, reduced weight gain, reduced feed efficiency, damage to body organs, interference in reproduction is many times greater than that of immediate mortality and morbidity. [34] Concluded that in animals, adverse effects of AF also include reduction in growth rate and feed efficiency, decreased egg production and hatchability, and increased susceptibility to disease. In addition, residues of AF from animals can appear in edible animal products for human consumption, which raises public health concerns. [35,36] found that in chicken, B₁ is metabolized into M₁ and B₂ in the liver and NADP linked enzyme system reduces B₁ and B₂ to cyclopentanol and aflatoxinol. Aflatoxin B₁ impairs all important production parameters in poultry including weight gain, feed intake, feed conversion efficiency, pigmentation, processing yield, egg production, and male and female reproductive performance. [19] said all ducklings fed 100% M diet had lower growth performance ($P < 0.05$) ADG compared with 0%. [36,37,38] reported that dietary AF exposure reduces weight gain and feed intake, and worsens feed efficiency. The response of animals to AF-contaminated feed depends on the AF concentration, animal species, and age and sex. The reduced growth rate because of AF ingestion in the diet is primarily due to the reduction in feed intake. Generally, 0.95 mg/kg AF in the diet reduces weight gain by 11 percent because of, in part, reduced feed intake and metabolic inefficiencies from liver and GIT damage. [38,39,40] found that, most mycotoxicoses of poultry are caused by an intake of low concentration of

contaminants over a long whit the typical chronic symptoms of poor growth, poor feed efficiency, and suboptimal production. Ingestion of higher concentration however leads to acute clinical symptoms associated with specific vital organs, the immune system, and other aspects of avian physiology as well as mortality. [41] reported that, aflatoxins contained in the mold-exposed diet significantly reduced daily weight gain and feed intake of male ducks. Compared with normal-diet group, presence of AFs in the diet significantly reduced weights of meat male ducks at 7, 14, 21, 28, and 35 days of age, significantly reduced daily weight gain and daily feed intake at different periods (1e7 days of age, 15e21 days of age, 22e28 days of age, 29e35 days of age, and significantly increased their F:G at different ages (except for days 8e14; $P < 0.05$).

Table (2): Effect of aflatoxin B₁ on body weight gain of ducklings and their improvement after two weeks by Propolis

| Groups | BW (g) | | L. (g) | %L | %R |
|-----------------|-----------|---------------|--------|------|-------|
| | Zero time | After 14 days | | | |
| G1 | 400.00 | 631.00 | 139 | 81.9 | 18.1 |
| G2 | 406.00 | 622.67 | 114 | 80.9 | 19.1 |
| G3 | 404.00 | 671.00 | 99 | 87.1 | 12.9 |
| G4 | 417.00 | 683.00 | 87 | 88.7 | 11.3 |
| G5 | 466.00 | 500.00 | 34.00 | 4.41 | 95.59 |
| G6 (control) | 410.00 | 770.00 | | | |
| L.S.D@1% | 2.164 | 24.193 | | | |
| L.S.D@5% | 1.488 | 16.629 | | | |

*BW=Body Weight ; L=Loss; %L = Loss percent; %R=Reduction

3.3 Improve biochemical function (improve blood function)

Effect of aflatoxin B₁ on blood function as result of biochemical analysis presented that, aflatoxin B₁ can cause damage to organ systems, increase significantly ($P < 0.01$ & $P < 0.05$) all tested biochemical parameter determined as Urea m mol/L, Creatinine mg/dl, SGPT U/L and SGOT U/L compared with un-treated control group 6 (Free aflatoxin B₁) as shown in **Table (3)**. The effects of aflatoxin B₁ for two weeks on serum biochemical parameters of ducklings compared with control group indicated that, control group was in normal limit, but were found to differentiation between biochemical parameters i.e. urea, Creatinine, SGPT U/L and SGOT U/L when ducklings received aflatoxin B₁ for two weeks. Higher significant ($P < 0.01$ & $P < 0.05$) was found in between aflatoxin B₁ alone group 5 and the control group 6 (Free aflatoxin B₁). On the other hand analysis of liver function resulted that, significantly ($P < 0.01$ & $P < 0.05$) increase SGPT from 34.33 U/L to 56.67 U/L with 65.1% reduction for group 1 (ducklings received aflatoxin B₁ plus 2% propolis extract), group 2 received aflatoxin B₁ plus 5% propolis extract record 52.67 U/L equal 53.4% reduction, group 3 received aflatoxin B₁ plus 10% propolis extract gave 49.00 U/L and 42.7% reduction, group 4 received aflatoxin B₁ plus 20% propolis extract gave 41.0 U/L and 19.4% reduction while, group 5 received aflatoxin B₁ contaminated diet feed had increase ($P < 0.01$ & $P < 0.05$) serum SGPT U/L and SGOT U/L concentrations as well as increase ($P < 0.01$ & $P < 0.05$) Urea m mol/L, and Creatinine mg/dl concentration compared with concentrations in those fed diet free aflatoxin B₁. it also showed that increase of SGOT U/L increased from 63.67 to 79.00 in control (free from aflatoxin) with 24.1% reduction while, group 2 received aflatoxin B₁ plus 5% propolis extract record

76.33 equal 19.9% reduction group 3 received aflatoxin B₁ plus 10% propolis extract gave 72.00 U/L and 13.1 reduction, group 4 received aflatoxin B₁ plus 20% propolis extract gave 65.33 and 2.6% reduction while, group 5 received aflatoxin B₁ only (free propolis extract) gave 84.00 equal 31.9% reduction. On the other hand analysis of kidney function resulted that, significantly ($P < 0.01$ & $P < 0.05$) increase creatinine from 0.45 to 0.55 with 22.2% reduction for group 1 (ducklings received aflatoxin B₁ plus 2% propolis extract), group 2 received aflatoxin B₁ plus 5% propolis extract record 0.53 equal 17.8% reduction, group 3 received aflatoxin B₁ plus 10% propolis extract gave 0.52 and 15.6 reduction, group 4 received aflatoxin B₁ plus 20% propolis extract gave 0.45 and 00% reduction while, group 5 received aflatoxin B₁ only (free propolis extract) gave 0.56 equal 24.4% reduction. the table also showed Urea conc which increase from 14.67 to 18.7 with 27.5% reduction for group 1 (ducklings received aflatoxin B₁ plus 2% propolis extract), group 2 received aflatoxin B₁ plus 5% propolis extract record 17.3 equal 17.9% reduction, group 3 received aflatoxin B₁ plus 10% propolis extract gave 16.0 and 9.1 reduction, group 4 received aflatoxin B₁ plus 20% propolis extract gave 15.0 and 2.2% reduction while, group 5 received aflatoxin B₁ only (free propolis extract) gave 19.0 equal 29.5% reduction. [42,43] reported that, mycotoxins can cause damage to organ systems, reduce production and reproduction, and increase diseases by reducing immunity. Some mycotoxins are carcinogens, some target liver, kidney, digestive tract or the reproductive system. [33] stated that, in contrast, recent literature reported adverse effects at concentrations as low as 0.02 mg/kg. A plausible explanation of these differences between earlier and more recent reports could be that modern broilers have more efficient nutrient conversion demanding faster hepatic metabolism, which in turn results in a higher metabolism of AFB₁. [34,38] reported that the lower tolerance of ducks also could be explained by a lower activity of hepatic enzymes responsible for cellular detoxification and excretion of a variety of toxic substances. In contrast, recent literature reported adverse effects at concentrations as low as 0.02 mg/kg. A plausible explanation of these differences between earlier and more recent reports could be that modern broilers have more efficient nutrient conversion demanding faster hepatic metabolism, which in turn results in a higher metabolism of AFB₁. [45,38] concluded that enzyme activities are modulated following AF consumption. An increased release of enzymes from the pancreas to the intestinal tract might be a consequence of pancreatic damage. Very low doses of AFB₁ (0.02 and 0.04 mg/kg) have reduced the apparent digestibility of crude protein by 8-13 percent in ducks. Similarly, it has been suggested that dietary AF increases the amino acid requirements, and it appears to negatively impact ducks more than chickens.

Tabl Table (3): Improve biochemical changes (improve kidney and liver functions)

| Groups | Blood functions (Enzymatic analysis) | | | | | | | |
|--------------|--------------------------------------|------|----------|------|------------------|------|--------------|------|
| | Liver functions | | | | Kidney functions | | | |
| | SGPT U/L | R% | SGOT U/L | R% | Creatinine mg/dl | R% | Urea m mol/L | R% |
| G1 | 56.67 | 65.1 | 79.00 | 24.1 | 0.55 | 22.2 | 18.7 | 27.5 |
| G2 | 52.67 | 53.4 | 76.33 | 19.9 | 0.53 | 17.8 | 17.3 | 17.9 |
| G3 | 49.00 | 42.7 | 72.00 | 13.1 | 0.52 | 15.6 | 16.0 | 9.1 |
| G4 | 41.00 | 19.4 | 65.33 | 2.6 | 0.45 | 0 | 15.0 | 2.2 |
| G5 | 60.00 | 74.8 | 84.00 | 31.9 | 0.56 | 24.4 | 19.0 | 29.5 |
| G6 (control) | 34.33 | | 63.67 | | 0.45 | | 14.67 | |
| L.S.D@1% | 13.327 | | 20.521 | | 0.048 | | 2.485 | |
| L.S.D@5% | 9.160 | | 14.105 | | 0.033 | | 1.533 | |

* SGPT = Serum glutamic pyruvic transaminase; SGOT= Serum glutamic oxaloacetic transaminase

3.4 Effect of aflatoxin B₁ exposure on intestinal morphology and its improved

Effect of aflatoxin B₁ exposure on intestinal morphology consumption of aflatoxin B₁ cause a few or many of a variety of symptoms, including: opportunistic disease, present because of mycotoxin-induced immune suppression, however leads to acute clinical symptoms associated with specific vital organs, Liver as a key player of AF toxicity and sensitivity within Poultry. Liver damage was occurred. In the affected birds metabolic changes lead to enlargement of liver, kidney and spleen as well as decrease in the size of bursa of fabricus as shown in **Figs. (2-4)** as a result, liver is greatly enlarged, yellow and friable (easily broken) compared with control group (free aflatoxin B₁). Fat accumulates inside the cell of liver as clear vacuoles compared with control group (free aflatoxin B₁). While duckling received aflatoxin B₁ plus propolis extract were enhanced. Continuous enhancement with increasing propolis extract comparable to control. Similar results were obtained by [46,47] they reported that, decreased feed intake along with increased liver weights in birds is consistent with earlier reports.

[48] concluded that an average AF concentration of 0.95 mg/kg reduced both feed intake and daily weight gain by 11 percent, and worsened feed conversion by 6 percent. In the affected birds metabolic changes lead to enlargement of liver, kidney and spleen as well as decrease in the size of bursa of fabricius, thymus and testes. With high dose exposure, fat accumulates inside the cell of liver as clear vacuoles. As a result, liver is greatly enlarged, yellow and friable (easily broken). There is general agreement that dietary AF reduces weight gain and feed intake, and worsens feed efficiency. Previous research indicated that the reduced growth rate because of AF ingestion in the diet is primarily due to the reduction in feed intake. [48,49] found that, aflatoxicosis represents one of the serious diseases of poultry, livestock and other animals. *Aspergillus flavus* is known to produce a group of extremely toxic metabolites, of which aflatoxin B₁ (AFB₁) is most potent. Avian species especially chickens; goslings, ducklings and turkey poults are most susceptible to AFB toxicity. External examination of carcass did not show any disease changes. On post mortem examination, the carcass revealed large cirrhotic pale friable liver with perihepatitis. Heart, Lungs, Spleen and kidney were normal. Salpingitis, impaction of the oviduct with cheesy material and egg peritonitis were also noted. The case was diagnosed as aflatoxicosis. Case reports of aflatoxicosis in ducks are rare. Chronic exposure to low levels of aflatoxin can result in cancer and immunosuppression. Decreased feed intake along with increased liver weights in birds is consistent with earlier reports. Even though prevention and avoidance are the best way to control aflatoxicosis, natural contamination of crops with *A. flavus* is some times unavoidable. [46,19] Aflatoxin at a dietary concentration of 1 mg/kg or more caused severe reductions in growth and immune response in broilers, whereas 2 mg/kg increased the relative weight of the liver and decreased the relative weight of the bursa of Fabricius.



(group 5) Control G6

(group 5) Control G6

Fig. (2): Showing enlarged kidneys of duckling treated with only aflatoxin (group 5) in relation to control one .

Fig. (3): Showing enlarged liver and conjunction of duckling treated with only aflatoxin (group 5) compared to control one .



(group 2)

(group 3)

(Control G6)

Fig. 4 Showing small size gall bladder in control group and enlarged gall bladder of duckling treated with aflatoxin plus proplis group 2 (5% conc.) as well as group 3 (10%conc.) in relation to control one (Control G6).

3.5 Improve Kidney weights of ducklings given feed contaminated with aflatoxin B₁

Effect of aflatoxin B₁ exposure on average Kidney weight of duckling and its control were studied. Data were tabulated in **Table (4)** the presented data showed that enlargement in kidney weight in contaminated groups.

Aflatoxin B₁ alone was found to significantly ($P < 0.01$ & $P < 0.05$) increase average kidney weight of all tested ducklings compared with the control group (Un-treated). It was increased from 4.5 g to 6.9 g when ducklings were given feed contaminated with 0.018 ng /100g of AFB₁. Whereas, all ducklings received Propolis extracts plus aflatoxin B₁ were improved and appeared comparable to the control. Propolis extract was found significantly ($P < 0.01$ & $P < 0.05$) improve all kidney weight. Continuous improve kidney weight with increasing the concentration of propolis extract at 2%, 5%, 10%. This improve was 6 g in average kidney with 2%. While at 5% it gives 5.70 g , at 10% it gives 5.6 g Enhanced average kidney weight was 5.5 g which recorded with 20% propolis as compared with untreated group(Control G6).

Table (4): Improve average Kidney weight of ducklings exposed aflatoxin B₁ by using propolis extract

| Groups | Kw. | I | % I | %R |
|-----------------|-------|------|------|-------|
| G1 | 6.00 | 1.5 | 0.25 | 99.75 |
| G2 | 5.70 | 0.73 | 16.2 | 83.8 |
| G3 | 5.60 | 1.1 | 19.6 | 80.4 |
| G4 | 5.50 | 1 | 18.2 | 81.8 |
| G5 | 6.90 | 2.4 | 34.8 | 65.2 |
| G6 (control) | 4.50 | | | |
| L.S.D@1% | 0.581 | | | |
| L.S.D@5% | 0.381 | | | |

*Kw.=kidney weight; I=increased; % I =increased percent; %R=Reduction

3.6 Histological studies

The biochemical results reported in the current study were confirmed by the histological results. Microscopic examination of liver and kidney tissues showing, changes as well as enhanced of histological tissues were confirmed and photographed as shown in figs (1-38).

3.6.1 For control ducklings G 6 (free aflatoxin B₁)

No histopathological changes were detected in the examined livers and kidneys of these ducklings. The liver showed normal histological criteria of blood vessels, bile ducts and hepatic cords. Rarely small numbers of hepatocytes showed vacuolar and hydropic degeneration (**Fig. 5a**). The kidneys revealed normal histological appearance of both cortex and medulla. The renal cortex showed normal histological structure of glomeruli and convoluted tubules (**Fig. 5b**).

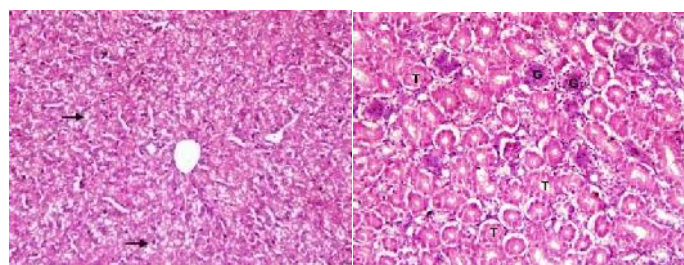

Fig. 5 a Liver of control duckling, and **b** showing normal histological criteria of hepatic tissue with vacuolar and hydropic degeneration of some hepatocytes (arrow). H&E stain x 200.

Fig. 5b kidney of control duckling, Group 6, showing normal histological criteria of glomeruli (G) and renal tubules (T). H & E stain x 200.

3.6.2 Effect of aflatoxin B₁ alone on liver and kidney tissue of ducklings (G 5)

Ducklings received feed contaminated with 0.018 ng/ml aflatoxin B₁ at rate 1 ml/100 g feed resulted that, the livers showed congestion of the central veins and portal blood vessels. Fibrin thrombi were noticed in the lumen of central and portal veins (**Fig. 6**). Activation of Von Kupffer's cells and presence of small numbers of macrophages and lymphocytes were noticed in the dilated sinusoids (**Fig. 7**). Perivascular edema mixed with inflammatory cellular infiltration mainly lymphocytes (**Fig. 8**) was occasionally observed. Multifocally, the perivascular interstitium was expanded by mononuclear cellular aggregates (**Fig.9**) mainly macrophages and lymphocytes (**Fig. 10**). Similar areas of mononuclear cellular aggregation displaced the hepatocytes were seen. Diffusely, the hepatic parenchyma was distorted by marked vacuolar and hydropic degeneration of the hepatocytes characterized by swollen, pale, vacuolated cytoplasm (**Fig. 11**). Focal areas of coagulative necrosis characterized by retention of hepatic cord architecture and shrunken hepatocytes with homogenous eosinophilic cytoplasm and pyknotic nuclei. Occasionally, lytic necrosis of the hepatocytes characterized by loss of hepatic cord architecture and replaced by erythrocytes, fibrin and small numbers of inflammatory cells were noticed (**Fig.12**). Moreover, the portal areas revealed mononuclear cellular infiltration and hyperplasia of the biliary epithelium.

The examined kidneys revealed congestion of the cortical blood vessels and intertubular capillaries (**Fig. 13**). There were aggregates of mononuclear inflammatory cells, mainly macrophages and lymphocytes, separating surrounding and effacing variable areas of renal architecture in the cortex (**Fig. 14**). The glomeruli were enlarged and revealed either degeneration of glomerular tufts characterized by vacuolization of mesangial/endothelial cells (**Fig. 15**) or coagulative necrosis with retention of tuft architecture, hypereosinophilic cytoplasm and pyknosis (**Fig. 16**). Multifocally, there was vacuolar and hydropic degeneration of the lining epithelial cells of some proximal and distal convoluted tubules characterized by swollen pale vacuolated cytoplasm (**Fig. 17**). Coagulative necrosis of tubular epithelial cells characterized by hypereosinophilic cytoplasm and pyknotic nuclei were also detected (**Fig. 18**). The lumina of some renal convoluted tubules contained homogenous, brightly eosinophilic material (hyaline casts) (**Fig. 19**). Moreover, remaining tubules at all levels were moderately to markedly ectatic and lined by attenuated epithelium.

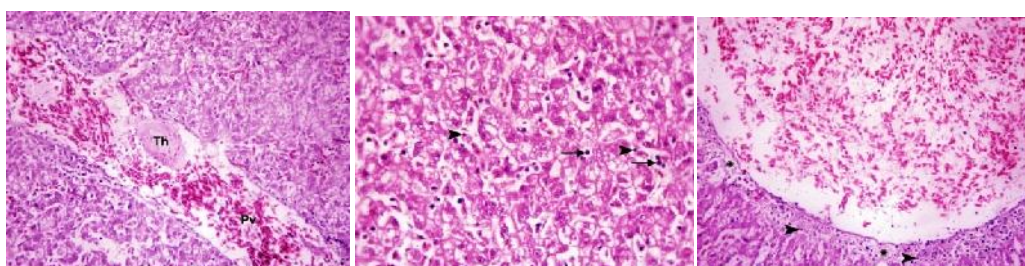

Fig. (6): Liver of duckling treated with aflatoxin, Group 5, showing marked dilatation and congestion of portal vein (PV) with fibrin thrombus (Th) in the lumen. H&E stain x 200.

Fig. (7): Liver of duckling treated with aflatoxin, Group 5, showing small numbers of macrophages (arrow) and lymphocytes (arrow head) in the dilated sinusoids. H&E stain x 400.

Fig. (8): Liver of duckling treated with aflatoxin, Group 5, showing perivascular edema (asterisk) mixed with lymphocytic cellular infiltration (arrowhead). H&E stain x 200.

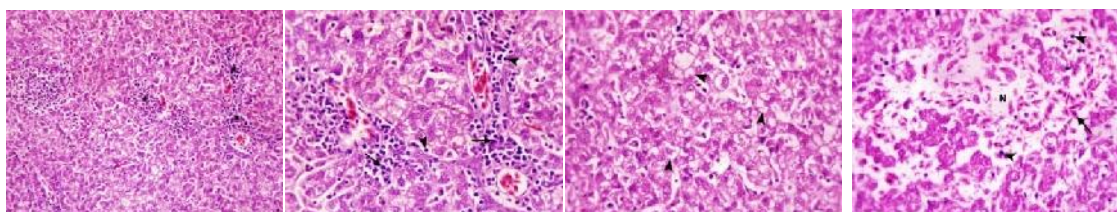

Fig. 9 Liver of duckling treated with aflatoxin, Group 5, showing perivascular mononuclear cellular aggregates (asterisk). H&E stain x 200.

Fig. 10 Hight power of the previous figure showing perivascular mononuclear cellular aggregates mainly macrophages (arrow) and lymphocytes (arrow head). H&E stain x 400.

Fig. 11 Liver of duckling treated with aflatoxin, Group 5, showing marked vacuolar and hydropic degeneration of the hepatocytes characterized by swollen, pale, vacuolated cytoplasm (arrowhead). H&E stain x 400.

Fig. 12 Liver of duckling treated with aflatoxin, Group 5, showing lytic necrosis (N) of the hepatocytes characterized by loss of hepatic cord architecture and replaced by erythrocytes (arrow), fibrin and small numbers of inflammatory cells (arrowhead). H&E stain x 400.

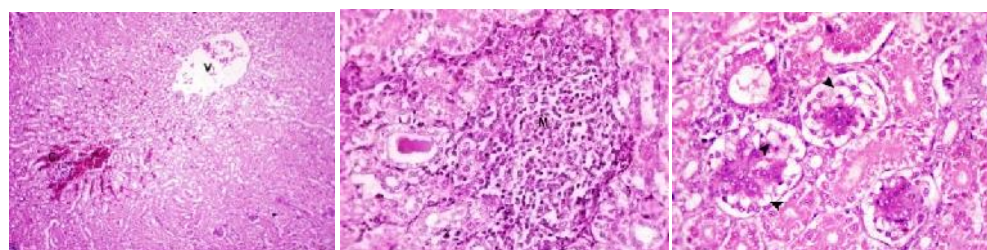

Fig. 13 Kidney of duckling treated with aflatoxin, Group 5, showing congestion of the cortical blood vessels (V) and intertubular capillaries (C) . H&E stain x 100.

Fig. 14 Kidney of duckling treated with aflatoxin, Group 5, showing aggregates of mononuclear inflammatory cells (M), separating, surrounding and effacing variable areas of renal architecture in the cortex. H&E stain x 400.

Fig. 15 Kidney of duckling treated with aflatoxin, Group 5, showing enlarged glomeruli with degeneration of glomerular tufts characterized by vacuolization (arrowhead) of mesangial/endothelial cells. H&E stain x 400.

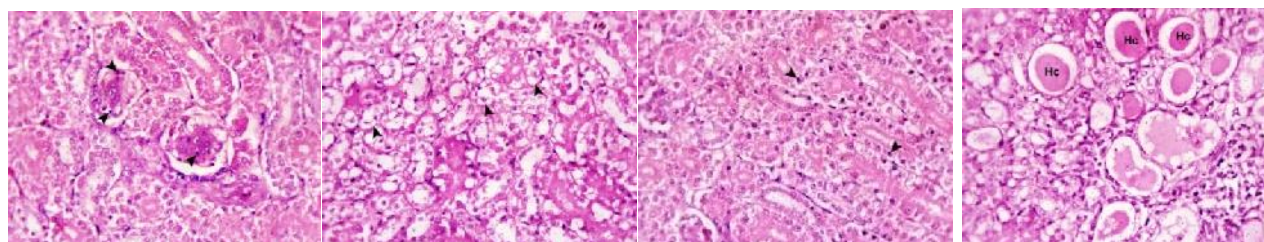

Fig. 16 Kidney of duckling treated with aflatoxin, Group 5, showing coagulative necrosis of glomerular tuft cells with retention of tuft architecture, hyper eosinophilic cytoplasm and pyknosis(arrowhead). H&E stain x 400.

Fig. 17 Kidney of duckling treated with aflatoxin, Group 5, showing marked vacuolar and hydropic degeneration of the lining epithelial cells of some proximal and distal convoluted tubules characterized by swollen pale vacuolated cytoplasm(arrowhead). H&E stain x 400.

Fig. 18 Kidney of duckling treated with aflatoxin, Group 5, showing coagulative necrosis of tubular epithelial cells characterized by hyper eosinophilic cytoplasm and pyknotic nuclei (arrowhead). H&E stain x 400.

Fig. 19 Kidney of duckling treated with aflatoxin, Group 5, showing hyaline casts (Hc) in the lumen of some renal convoluted tubules. H&E stain x 400.

7. Improve liver and kidney tissues by using propolis extract

7.1 Ducklings received Aflatoxin B₁ plus propolis 2% (G 1)

The livers of the treated ducklings showed congestion of the central veins, portal blood vessels. Perivascular edemas infiltrated with mononuclear inflammatory cells were noticed in few cases. There were fibrin thrombi partially or completely occluded the lumen of portal veins; the portal areas revealed mild hyperplastic proliferation of the bile duct epithelium (**Fig. 20**). Multifocally, the surrounded hepatocytes exhibited mild to moderate degeneration characterized by discrete pale variable sizes cytoplasmic vacuoles (**Fig. 21**). Occasionally, individual coagulative necrosis of the hepatocytes hyper eosinophilic cytoplasm and pyknosis shrunken hepatic cells with hyper eosinophilic cytoplasm and pyknotic nuclei were also noticed (**Fig. 22**).

The examined kidneys revealed congestion of the renal blood vessels and intertubular capillaries. The renal cortex revealed perivascular edema mixed with few numbers of lymphocytes. Rarely, glomerular tufts exhibited necrosis of mesangial/endothelial cells characterized by hyper eosinophilic cytoplasm and pyknosis Multifocally, the cortical renal tubules were lined by swollen, and vacuolated epithelial cells (degeneration) (**Fig. 23**) or occasionally by epithelial cells with hyper eosinophilic cytoplasm and pyknotic nuclei (necrosis) (**Fig. 24**).

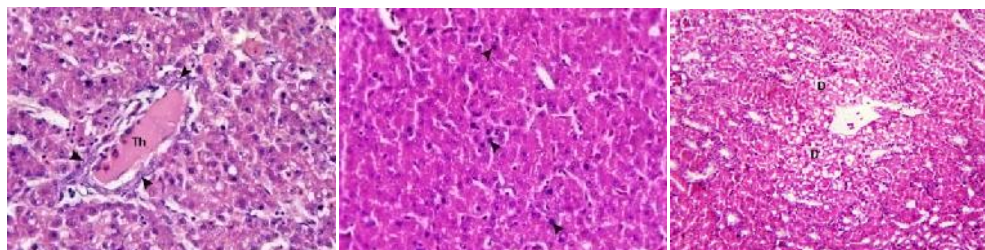

Fig. 20 Liver of duckling treated with aflatoxin and propolis at 2%, Group 1, showing fibrin thrombus (Th) in the lumen of portal vein and the mild hyperplastic proliferation of the bile duct epithelium (arrowhead). Note also cytoplasmic vacuoles in the hepatocytes. H&E stain x 400.

Fig. 21 Liver of duckling treated with aflatoxin plus propolis extract at 2%, Group 1, showing individual coagulative necrosis of the hepatocytes with hypereosinophilic cytoplasm and pyknotic nuclei (arrowhead). H&E stain x 400.

Fig. 22 Kidney of duckling treated with aflatoxin plus propolis extract at 2%, Group 1, showing vacuolar and hydropic degeneration (D) of renal tubules. H&E stain x 200.

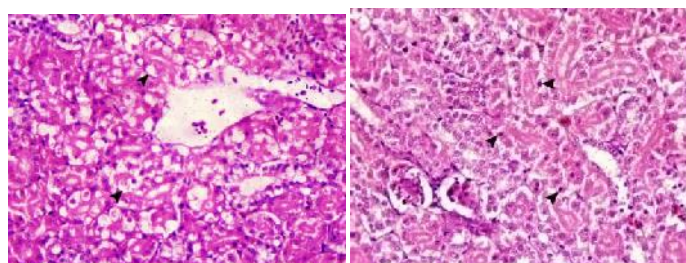

Fig. 23 High power of the previous figure showing degenerated renal tubules lined by swollen, vacuolated epithelial cells (arrowhead). H&E stain x 400..

Fig. 24 Kidney of duckling treated with aflatoxin plus propolis extract at 2%, Group 1, showing necrotic renal tubules lined by epithelial cells with hypereosinophilic cytoplasm and pyknotic nuclei (arrowhead). H&E stain x 400.

7.2 Ducklings received Aflatoxin B₁ plus propolis 5% (G 2)

The livers showed congestion of the portal blood vessels and leucocytic cellular infiltration in the portal areas particularly lymphocytes (**Fig. 25**). Fibrin thrombi partially or completely occluded the lumen of portal veins were attached to the blood vessel wall (**Fig. 26**). Multifocally, degenerative changes of the hepatocytes in the form of vacuolar and hydropic degeneration were commonly observed around central veins (**Fig. 27**). Occasionally, individual to random areas of coagulative necrosis characterized by retention of hepatic cord architecture and shrunken hepatocytes with hypereosinophilic cytoplasm and pyknotic nuclei were noticed (**Fig. 28**). The portal areas revealed mild hyperplasia of the biliary epithelium. Furthermore, periductal infiltrate by moderate numbers of lymphocytes was also detected(**Fig. 29**).

The examined kidneys revealed congestion of the cortical blood vessels and intertubular capillaries with focal areas of intertubular hemorrhages (**Fig. 30**). Rarely, the blood vessels revealed hypertrophy and vacuolar degeneration of the wall. Multifocally, the proximal and distal convoluted tubules in the renal cortex showed either coagulative necrosis or degenerative changes characterized by cloudy swelling, vacuolar and hydropic degeneration of their lining epithelium (**Fig. 31**). Necrotic tubular epithelial cells were hypereosinophilic with shrunken, pyknotic nuclei, loss of cellular detail, and karyolysis (**Fig. 32**). Degenerated tubular epithelial cells were occasionally swollen with pale vacuolated cytoplasm (**Fig.33**) .

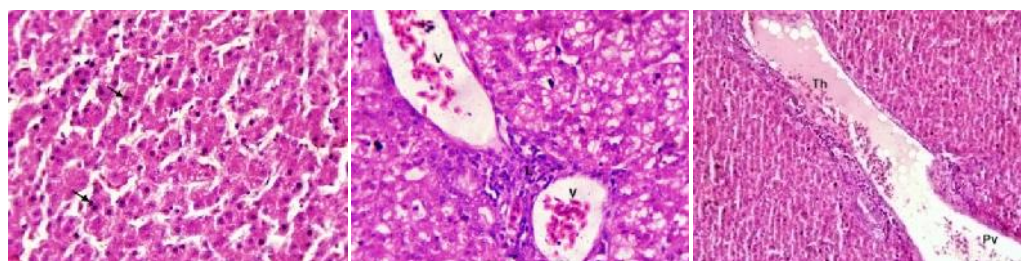

Fig. 25 Liver of duckling treated with aflatoxin and propolis 5%, Group 2, showing individual coagulative necrosis of the hepatocytes with hypereosinophilic cytoplasm and pyknotic nuclei (arrow). H&E stain x 400.

Fig. 26 Liver of duckling treated with aflatoxin plus propolis extract at 5%, Group 2, showing congestion of the portal blood vessels (V) and lymphocytic cellular infiltration (L) in the portal areas. H&E stain x 400.

Fig. 27 Liver of duckling treated with aflatoxin plus propolis extract at 5%, Group 2, showing fibrin thrombus (Th) were attached to the wall of portal vein (Pv). H&E stain x 100.

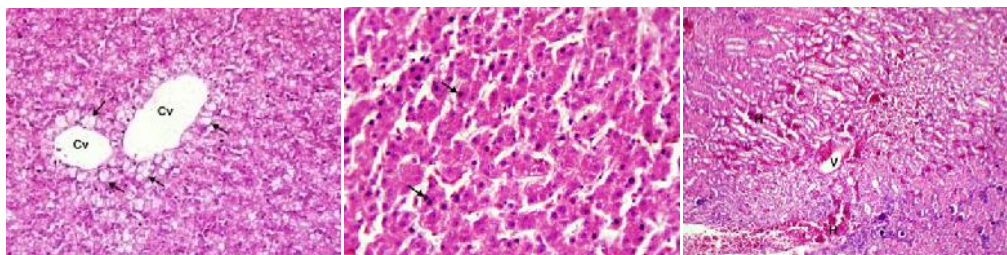

Fig. 28 Liver of duckling treated with aflatoxin plus propolis extract at 5%, Group 1, showing vacuolar and hydropic degeneration (arrow) of the hepatocytes around central veins (CV). H&E stain x 200.

Fig. 29 Liver of duckling treated with aflatoxin extract plus propolis at 5%, Group 2, showing individual coagulative necrosis of the hepatocytes with hypereosinophilic cytoplasm and pyknotic nuclei (arrow). H&E stain x 400.

Fig. 30 Kidney of duckling treated with aflatoxin plus propolis extract at 5%, Group 2, showing congestion of the cortical blood vessels (V) and intertubular capillaries with focal areas of intertubular hemorrhages (H). H&E stain x 100.

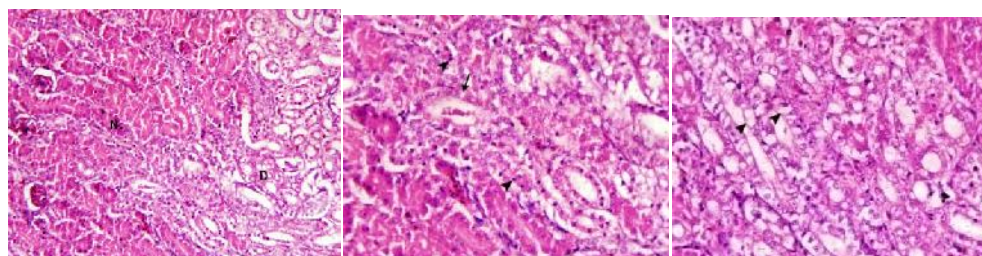

Fig. 31 Kidney of duckling treated with aflatoxin plus propolis extract at 5%, Group 2, showing coagulative necrosis (N) and degenerative changes (D) of the lining epithelium of proximal and distal convoluted tubules in the renal cortex. H&E stain x 200.

Fig. 32 Kidney of duckling treated with aflatoxin plus propolis extract at 5%, Group 2, showing necrotic tubular epithelial cells with shrunken, pyknotic nuclei (arrowhead), loss of cellular detail, and karyolysis (arrow). H&E stain x 400.

Fig. 33 Kidney of duckling treated with aflatoxin plus propolis extract at 5%, Group 2, showing degenerated tubular epithelial cells with swollen pale vacuolated cytoplasm (arrowhead). H&E stain x 400.

7.3 Ducklings received Aflatoxin B₁ plus propolis 10% (G 3)

The livers of the treated ducklings showed congestion of the central veins and portal blood vessels, with mild perivascular inflammatory cellular infiltration mainly lymphocytes (**Fig. 34**). Multifocally, there were random areas of vacuolar and hydropic degeneration of the hepatocytes characterized by swollen pale vacuolated

cytoplasm (**Fig. 35**). Occasionally, individual coagulative necrosis of the hepatocytes characterized by retention of hepatic cord architecture and shrunken hepatocytes with hypereosinophilic cytoplasm and pyknotic nuclei were noticed.

The examined kidneys revealed congestion of the renal blood vessels and intertubular capillaries with focal areas of intertubular hemorrhages (**Fig. 36**). The glomeruli and renal convoluted tubules in both cortex and medulla revealed normal histological appearance similar to control group. It was enhancement as shown in (**Fig. 37**). Rarely, few tubules were lined by swollen, vacuolated epithelial cells (degeneration) or by epithelial cells with hypereosinophilic cytoplasm and pyknotic nuclei (necrosis). It was the best concentration used.

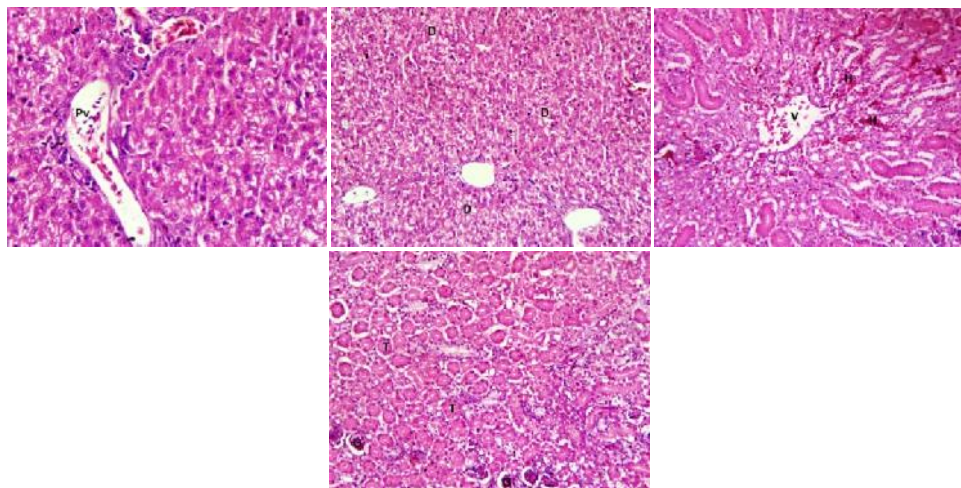

Fig. 34 Liver of duckling treated with aflatoxin plus propolis extract at 10%, Group 3, showing congestion of the portal blood vessels (Pv), with mild perivascular inflammatory cellular infiltration mainly lymphocytes (L). H&E stain x 400.

Fig. 35 Liver of duckling treated with aflatoxin plus propolis extract at 10%, Group 3, showing random areas of vacuolar and hydropic degeneration (D) of the hepatocytes characterized by swollen pale vacuolated cytoplasm. H&E stain x 200.

Fig. 36 Kidney of duckling treated with aflatoxin plus propolis extract at 10%, Group 3, showing congestion of the renal blood vessels (V) and intertubular capillaries with focal areas of intertubular hemorrhages (H). H&E stain x 200.

Fig. 37 Kidney of duckling treated with aflatoxin plus propolis extract at 10%, Group 3, showing normal histological appearance of the glomeruli (G) and renal convoluted tubules (T) in the cortex. H&E stain x 200.

7.4 Ducklings received Aflatoxin B₁ plus propolis 20% (G 4)

The microscopical examination of livers showed congestion of the central veins and portal blood vessels. Multifocally, mild vacuolar and hydropic degeneration of the hepatocytes characterized by swollen pale vacuolated cytoplasm were seen (**Fig. 38**). However, variable areas of hepatic parenchyma preserve normal histological criteria as a result of liver improvement.

The examined kidneys revealed congestion of the renal blood vessels and intertubular capillaries. The renal cortex revealed massive areas of hemorrhages around the congested blood vessel (**Fig. 39**) and in between the convoluted tubules (**Fig. 40**). Moreover, the glomeruli and renal convoluted tubules in both cortex and medulla revealed normal histological appearance similar to control group (**Fig. 41**). It was improved exhibit the renal cortex revealed massive areas of hemorrhages around the congested blood vessel.

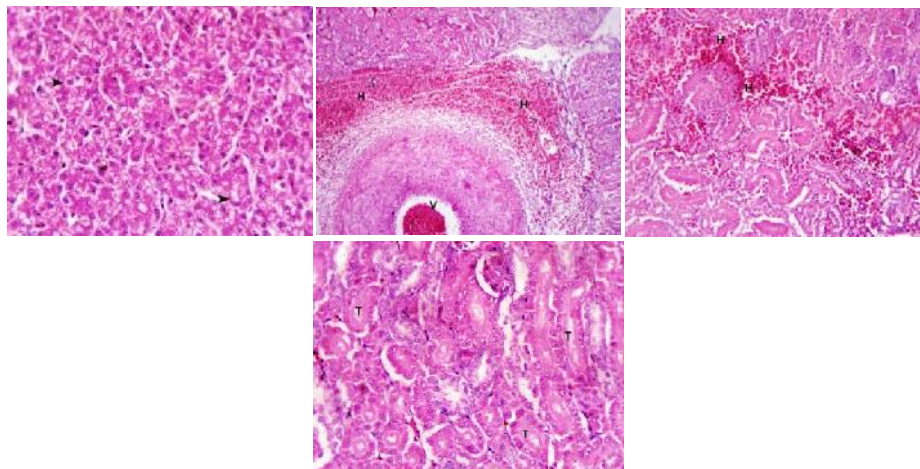

Fig. 38) Liver of duckling treated with aflatoxin plus propolis extract at 20%, Group 4, showing mild vacuolar and hydropic degeneration of the hepatocytes characterized by swollen pale vacuolated cytoplasm (arrow head). H&E stain x 200

Fig. 39 Liver of duckling treated with aflatoxin plus propolis extract at 20%, Group 4, showing massive areas of hemorrhages (H) around the congested blood vessel (V). H&E stain x 100.

Fig. 40 Liver of duckling treated with aflatoxin plus propolis extract at 20%, Group 4, showing massive areas of hemorrhages (H) in between the convoluted tubules. H&E stain x 200.

Fig. 41 Kidney of duckling treated with aflatoxin plus propolis extract at 20%, Group 4, showing normal histological appearance of renal convoluted tubules (T) in the cortex. H&E stain x 400.

Similar results were obtained by many investigators. [28,50] reported that, one to seven day old duckling given feed with concentration of 300 to 600 ppb of AFB₁ for 7 to 14 days had serious hepatic lesions, as well as significant death rate. [51] concluded that, the toxicity of aflatoxins in general may be categorized as acute or chronic. Acute aflatoxicosis causes marked signs of disease or death. The liver is usually pale, atrophied or necrotic. Symptoms include loss of appetite and lethargy leading to death. Chronic aflatoxicosis are not readily discernible in affected animals. Visible symptoms may include reduced growth, appetite, and feed efficiency. The liver may appear normal but histological examination will likely reveal abnormalities. Aflatoxins had detrimental effects, which increased with level, on phagocytotic ability and tumor necrosis factor-like substance secretion [51] and caused liver damage [52] in ducks. AF acts as an inhibitor of protein synthesis and, subsequently, dividing cells and tissues with a high protein turnover such as that found in the liver, immune system or gut epithelium, which is most susceptible to the toxic effects of AF. In this respect, exposure to AF has been demonstrated to suppress the immune response in poultry. AF can repress the development of the thymus gland or influence the relative weight of the bursa of Fabricius, which may result in serious deficiencies in both cellular and antibody responsiveness of the chicken immune system [52].

Conclusion: Moulds are capable of reducing the nutritional value of feedstuff as well as elaborating several mycotoxins. Aflatoxins are the most common mould toxin associated with poultry. Aflatoxins cause immunosuppression, decreased food intake. This study is one of the first where an antimicrobial property of propolis against *A. flavus* fungus which contaminant chicken and fish feeds. These results suggest that the propolis extract is excellent antifungal activities. This approach is considered as environmental friendly approach

in contrast to physical and biological techniques of detoxification. Various methods of decontamination are found to vary in their efficacy in toxin removal from feed products. The cost of the decontamination process is very important in choosing the cheapest and the most effective method in aflatoxin removal from the contaminated feed products.

References

1. **Pittet A.** Natural occurrence of mycotoxins in foods and feeds – an update review, *Rev. Méd. Vét.* 1998; 149; 479–492.
2. **Vasanthi S., Bhat, R. V.** Mycotoxins in foods-occurrence, health and economic significance and food control measures. *Ind. J. Med. Res.* 1998; 108:212-224.
3. **Fink-Gremmels J.** Mycotoxins in cattle feeds and carryover to dairy milk: A review. *Food Addit. Contam.* 2008; 25(2)::172-180.
4. **Wu, J.; Miller, D. and Casman, E. A.** Bt maize and mycotoxin reduction: economic impacts in the United States and the developing world. *J. Toxicol. Toxin Rev.* 2004; 23:397-424.
5. **Upadhaya S. D., Park M. A., Jong K. H.** A Review: Mycotoxins and Their Biotransformation in the Rumen. *Asian-Aust. J. Anim. Sci.* 2010; 23 (9): 1250 – 60.
6. **Krnjaja V., Stojanović Lj., Cmiljanić R., Trenkovski S., Tomašević D.** The prescience of potentially toxigenic fungi in poultry feed. *Biotechnology in Animal Husbandry.* 2008; 24 (5-6), p 87-93.
7. **Anonymous.** Feed quality problems and management strategies. <http://repository.seafdec.org.ph> on July 31, 2017 at 8:04 PM CST; cited from Cruz, P. S. (1996). *Fish Nutrition and Feeds '94 Proceedings*. Proceedings of the National Seminar-Workshop on Fish Nutrition and Feeds; SEAFDEC Aquaculture Department, Iloilo, Philippines, pp. 64-73.
8. **Dalvi, R. R.** An overview of aflatoxicosis of Poultry: Its characteristics, prevention and reduction. *Vet. Res. Commun.* 1986; 10 (1):429-443.
9. **Silici S., Unlu M., Vardar-Unlu G.** Antibacterial activity and phytochemical evidence for the plant origin of Turkish propolis from different regions. *World J Micro Biot.* 2007; 23: 1797-1803.
10. **Simone-Finstrom M., Spivak, M.** Propolis and bee health: the natural history and significance of resin use by honey bees. *Apidologie*, 2010; 41: 295-311.
11. **Mavri A., Abramovic H. Polak T., Bertocelj J., Jamnik P., Mozina S.S., Jersek, B.** Chemical properties and antioxidant and antimicrobial activities of Slovenian propolis. *Chem Biodivers.* 2012; 9: 1545-1558.
12. **Ammar M. I., El-Naggar M. A.** Screening and Characterization of Fungi and their associated Mycotoxins in some Fruit Crops. *International Journal of Advanced Research.* 2014; 2(4): 1216-27.
13. **Özdemir A. E., Çandır E. E., Kaplankiran M., Soylu E. M. N., Şahinler A. Gül.** The effects of ethanol-dissolved propolis on the storage of grapefruit cv. Star Ruby. *Turkish Journal of Agriculture and Forestry.* 2010; 34:155-162.
14. **Ngoepe E. C., Straker C.** Propolis as a natural antimicrobial agent for control of fungal pathogens of plants. Ph. D. Honours dissertation submitted to the University of the Witwatersrand, South Africa, 2004.
15. **Giovanelli L. C.** Evaluation of an Ethanolic Extract of Propolis as a Potential Pre- and Post-Harvest Fungicide for ‘Fuerte’ Avocado (*Persea americana* Mill.) Fruits and Orchards. M.Sc. degree, Faculty of Science, University of the Witwatersrand, Johannesburg. 2008; pp. 113.

16. **Embaby E. M., Nahed M. Ayaat, Mona M. Abd El-Galil, Nassr-Allah Abdel-Hameid, Mona M. Gouda.** Mycoflora and mycotoxin contaminated chicken and fish feeds. Middle East Journal of Applied Sciences. 2015; 05(04): 1044-54.
17. **Mehrim A. I., Salem, M. F.** Medicinal herbs against aflatoxicosis in Nile tilapia (*Oreochromis niloticus*): Clinical signs, postmortem lesions and liver histopathological changes. Egy. J. aquac. 2013; 3:1:13-25, ISSN: 2090-7877.
18. **NRC.** Nutrient Requirements of Poultry. 9th rev. ed. Natl. Acad. Press, Washington, DC, 1994.
19. **Wan X. L., Yang Z. B., Yang W. R., Jiang S. Z., Zhang G. G., Johnston S. L., Chi, F.** Toxicity of increasing aflatoxin B₁ concentrations from contaminated corn with or without clay adsorbent supplementation in ducklings. Poultry Science. 2013; 92:1244–53.
20. **Barham D., Trinder, P.** An improved color reagent for the determination of blood glucose by the oxidase system. Analyst. 1972; 97(151):142-45.
21. **Bartels H., Bohmer M., Heirli, C.** Serum creatinine determination without protein precipitation. Clin. Chem. Acta. 1972; 37: 193–197.
22. **Drury A. A., Wallington E. A.** Carleton's histological technique. 5th Ed., Oxford University press, New York, Toronto. 1980.
23. **Saddiq A. A., Kalifa S. A.** Impact of fungal content of some Arabic nuts to induce kidney toxicity and agonistic action of natural resources .African Journal of Microbiology Research. 2011; 5(9): 1046-1056.
24. **Omar N.** Effect of some aflatoxins on a lymphatic organ (spleen) of male albino rats (Histopathological Study) .The Egyptian Journal of Hospital Medicine. 2002; 48: 357– 367.
25. **Snedecor G. W., Cochran, W. G.** Statistical methods. 7th Ed. Iowa state Univ.Press.Ames Iowa, USA, 1989.
26. **Duncan D. B.** Multiple Rang and Multiple F Test. Biometrics. 1955; 11: 1- 42.
27. **Gimeno, A.** Los hongos y las Micotoxinas en la Alimentacion Animal ;Conceptos, Problemas,control y Recomendaciones. 2000; pp.1-49,en [www.engormix.com\(Ira:mictotoxinas.Seccion en espanol\)\(consultado en 2-11-2004](http://www.engormix.com(Ira:mictotoxinas.Seccion en espanol)(consultado en 2-11-2004).
29. **Bibu, K. J.** Aflatoxicosis in a white pekin duck. Veterinary World. 2011; Vol.4 No. (5): 215, published online at www.veterinary world .org 25-03
30. **Mariana, V. G.; María, L. F.; Silvia, L. R. G.; Pardo, A. G. and Pose, G. N.** Mycotoxins and Mycotoxigenic Fungi in Poultry Feed for Food-Producing Animals. The Scientific World Journal, 2014; Article ID 968215, 9
31. **Gauthier, J. and Ludlow R. Chicken.** Health For Dummies, Poultry Feeds and Feeding, Chapter II: Poultry Feeds and Feeding . Hand Book, Canadian Poultry Consultants Ltd. 2016; 1-877-449-3447, Powered By Google sites.
32. **Wu J., Miller D., Casman, E. A.** Bt maize and mycotoxin reduction: economic impacts in the United States and the developing world. J. Toxicol. Toxin Rev. 2004; 23:397-424.
33. **Yunus, A. W.; Razzazi-Fazeli, E. and Bohm, J.** “Aflatoxin B1 in Affecting Broiler's Performance, Immunity, and Gastrointestinal Tract: A Review of History and Contemporary Issues.” Toxins, 2011;3, 566-590.
34. **Bintvihok, A.** “Controlling aflatoxin danger to duck and duck meat.” World Poultry Sci J, 2001; 17, 18-20.
35. **Anjum, A. D.** Outbreak of infectious bursal disease in vaccinated chickens due to aflatoxicosis. Indian Journal of Animal Science, 1994; 71, 322-324.

36. **Verma, D.** New facts about mycotoxin control-intensive research in the field of mycotoxin deactivation gives new insights! Biomin India. 2007.
37. **Chen, X.; Grenier, B. and Applegate, T. J.** Applegate Aflatoxins in Poultry. Purdue Animal Sciences www.ag.purdue.edu/ANSC; Purdue extension, www.Extension.Purdue.Edu, 2013; 6 pages
38. **Mabbett, T.** “Keep feeds free from fungi,” *African Farming*, pp. 15–16, View at Google Scholar, 2004.
39. **Radziejewska, R. C.; Stuper, K. and Szablewski, T.** “Microflora and mycotoxin contamination in poultry feed mixtures from western Poland,” *Annals of Agricultural and Environmental Medicine*, 2013; 20(1): 30–35.
40. **Greco, (Mariana), V.; Franchi, (María), L.; Golba, (Silvia), L. R.; Pardo, A. G. and Pose, G. N.** Mycotoxins and Mycotoxigenic Fungi in Poultry Feed for Food-Producing Animals. *The Scientific World Journal*, Volume 2014, Article ID 968215, 9 pages.
41. **Chang, W.; Xie, Q.; Zheng, A.; Zhang, S.; Chen, Z.; Wang, J.; Liu, G. and Cai, H.** Effects of aflatoxins on growth performance and skeletal muscle of Cherry Valley meat male ducks. *Animal Nutrition*. 2016; 2, 186-191.
42. **Akande, K. E.; Abubakar, M. M.; Adegbola, T. A. and Bogoro, S. E.** Nutritional and health implications of mycotoxins in animal feeds: a review; *Pakistan J. Nutr.*, 2006; 5(5): 398-403.
43. **Sultana N., Hanif, N. Q.** Mycotoxin contamination in cattle feed and feed ingredients. *Pakistan Vet. J.* 2009; 29(4): 211-213.
44. **Grenier, B. and Applegate, T. J.** “Modulation of intestinal functions through the mycotoxin ingestion.” *Toxins*, In Press. 2012.
45. **Ortatatli M, H. Oguz.** Ameliorative effects of dietary clinoptilolite on pathological changes in broiler chicken during aflatoxicosis. *Res. Vet. Sci.* 2002; 71:59-66.
46. **Verma J., Johri T. S., Swain B. K., Ameena, S.** “Effect of graded levels of aflatoxin, ochratoxin and their combinations on the performance and immune response of broilers.” *British Poultry Science*. 2004; 45" 512-518.
47. **Andretta, I.; Kipper, M.; Lehnen, C. R.; Hauschild, L.; Vale, M. M. and Lovatto, P. A.** “Meta-analytical study of productive and nutritional interactions of mycotoxins in broilers.” *Poultry Science*, 2011; 90, 1934-1940.
48. **Jimeno, A.** Revision Generica del Problema de los Hongos y las Micotoxinas en la Alimentacion Animal. 1999; 1-53, en www.mycotoxin.com (consultado en 2-11-2004)
49. **Bautista, MN.; Lavilla-Pitogo, CR.; Subosa, PF. and Bagino ET.** Aflatoxin B1 contamination of shrimp feeds and its effect on growth and hepatopancreas of pre-adult *Penaeus monodon*. *J. Sci. Food Agric.* 1994; 65:5-11.
50. **Cheng, Y. H., T. F. Shen, and B. J. Chen.** Induction of changes in morphology, reactive nitrogen/oxygen intermediates and apoptosis of duck macrophages by aflatoxin B1. *Asian-australas. J. Anim. Sci.* 2002; 11:1639–1645.
51. **Ostrowski-Meissner, H. T.** Effect of contamination of diets with aflatoxins on growing ducks and chickens. *Trop. Anim. Health Prod.* 1983; 15:161–168.
52. **Celik, I.; Oguz, H.; Demet, O.; Donmez, H. H.; Boydak, M. and Sur, E.** “Efficacy of polyvinylpyrrolidone in reducing the immunotoxicity of aflatoxin in growing broilers.” *British Poultry Science*, 2000; 41, 430-439.