### Case Report 1 2 Carotid Body Tumour a Challenging 3 Management: Rare Case Report in Baghdad 4 Radiation Oncology Center, Medical City, 5 **Baghdad**, Iraq 6 7 8 9 10 11 ABSTRACT Background: Paragangliomas are rare asymptomatic painless tumors, originating from paraganglionic bodies of autonomous nerve system. The carotid body tumors are relatively rare tumor but constitute majority of head and neck paragangliomas about 70%. These tumours are generally benign but possess aggressive local growth potential. Aim of study: The purpose of this review article is to simplify understanding the basic and clinical aspects of this challenging tumour, which is the first time study in Iraq. Case presentation: We reported a case of 27 year-old female patient with a left neck swelling that had persisted for 5 years. She was first diagnosed and treated surgically by local excision in 2012. Histopathology revealed the histology of carotid body tumor. She was complaining of hypertension, headache, palpitation, and low grade fever. She was observed gradual onset of growing and pulsated lump on previous surgical scar site. At October 2017, the mass growing faster and she felt pulsation on lying on left side resulting in discomfort on sleep and deglutition. On physical examination a pulsating firm painless mass measuring about 6 x 5 x 4 cm in size was found on the left side of her neck. Pulsations were felt on deep palpation and a faint bruit was heard on auscultation. Work up done for her included laboratory tests, neck US, neck CT scan, carotid angiography and slid review of histopathology. All suggested recurrent carotid body tumor. Conclusion: Throughout more than four decades working in this field, we faced 2-3 cases of CBTs, so it is very rare tumour. It is a challenging tumour whether decide to treat by surgery or radiotherapy. The main step in management of CBT is excluding of others tumour may be present in same region. Surgery is treatment of choice while radiotherapy is standard treatment for recurrent cases. 12 Keywords: Carotid body tumour; Paraganglioma; Chemodectoma; Glomus cells; Carotid 13 14 Arteriography

15

# 16 1. INTRODUCTION

17

18 Carotid body tumour (CBT) or chemodectoma is a rare, highly vascular, mostly benign 19 tumour arising from the paraganglia of carotid body. CBTs are nonchromaffin 20 paragangliomas arising from the chemoreceptor cells found at the carotid bifurcation. The 21 tumour is highly vascular; its blood supply is the richest per gram of tissue of any tumour [1]. 22 The carotid body, which originates in the neural crest, is important in the body's acute 23 adaptation to fluctuating concentrations of oxygen, carbon dioxide, and pH. The carotid body 24 protects the organs from hypoxic damage by releasing neurotransmitters that increase the 25 ventilatory rate when stimulated [2]. There are three different types of CBTs have been 26 described: familial, sporadic and hyperplastic. The sporadic form is the most common type. 27 The familial type (10-20%) is more common in younger patients. The hyperplastic form is very common in patients with chronic hypoxia, which includes those patients living at a high 28 29 altitude and may be found in patients with COPD and cyanotic heart diseases. The first 30 anatomical description of carotid body was provided by Albrecht Von Haller in 1743 [2, 3]. 31 Histologically, carotid body tumors have a characteristic growth pattern often referred to as a 32 zellballen [6]. Carotid body tumors occur at any age but are typically diagnosed between the 33 third and sixth decades of life [5]. The usual presentation is a slow growing mass at the angle of mandible [2, 4, 9]. It is must involve thorough evaluation for primary tumour of the 34 35 thyroid, the oropharynx, and the nasopharynx is essential, since metastases to a cervical 36 lymph node is a much more frequent cause of a neck mass than CBTs [9]. Carotid body 37 tumors can be a diagnostic challenge for the clinician and lack of pre-operative diagnosis 38 has been reported in up to 30% of the cases in different series [4]. The diagnostic work-up of 39 CBT may involve one or more of the following: Duplex US scanning, CT, MRI, MRA, carotid 40 arteriography, and serum and urinary catecholamine level assessment [2]. The treatment 41 modalities for CBTs are surgical excision and/or radiotherapy [5, 9, 10, 11, 12, 13]. 42

### 43 2. CASE PRESENTATION

A 27 year-old female patient presented with a left neck swelling that had persisted for 5 44 years. She was first treated by local excision at 29<sup>th</sup> July 2012 in a private hospital. 45 Pathology revealed the histology of carotid body paraganglioma. She was in good health for 46 47 two years before she developed her signs and symptoms of catecholamine excess such as 48 hypertension, headache, palpitation, and weight loss. She was consulted many doctors and 49 centers for her problem and she kept on medical treatment and follow up. In the last nine 50 months she observed gradual onset of growing and pulsated lump on previous surgical scar 51 site. Suddenly in two weeks exactly in October 2017, before she came to Baghdad Radiation 52 Oncology Center, the mass growing faster and she felt pulsation on is lying on left side 53 resulting in discomfort on sleep and deglutition.

### 54 **1. Physical examination**

A pulsating firm painless and well circumscribed mass measuring about 6 x 5 x 4 cm in size was found on the left side of her neck, near the angle of the mandible. There were pressure symptom & more mobile transversely than vertically. Pulsations were felt on deep palpation and a faint bruit was heard on auscultation. She was complain of headache, tachycardia and hypertension.

- 60 **2. Work up**
- 61 **2.1.** Laboratory tests
- 62 CBC, ESR, RFT, LFT, electrolytes balance and urine analysis were done.
- 63 **2.2. Imaging**
- 64 CXR and Echo study also done.

### 65 **2.2.1. Neck US**

66 It revealed highly vascular ill-defined hypoechoic solid mass seen above level of Left carotid 67 bifurcation between ICA and ECA measured 35 x 20 mm, reaching up to lower border of

68 parotid gland suggestive of recurrent CBT. Normal other structures.

### 69 **2.2.2. CT scan of neck**

It demonstrated a well-circumscribed lobulated hypervascular, hypoechogenivic mass with splaying of the carotid bifurcation. The mass was heterogeneously intense enhancing soft tissue density mass of size 38 × 24 × 25 mm. the findings suggested recurrent CBT. There were no infiltration into adjacent structures is seen. Both thyroid lobes were normal in size, echogenicity, normal isthmus, no cervical LAP, normal both submandibular salivary glands, normal neck vessels and no SOL.

### 76 **2.2.3.** Carotid angiography of neck

77 It showed a well-defined highly vascular blush mass (density is 250 HU while in the carotid 78 artery is 340 HU), is about 33 x 27 x 25 mm, located at the lateral to both ICA and ECA of 79 left carotid arteries and about 2 cms above the carotid bifurcation. Mass is not intrinsic to 80 blood vessels & patency of the artery was preserved. This finding was considered to be consistent with a diagnosis of recurrent CBT. In compares with previous carotid angiography 81 82 done in June 2012, there was irregular solid oval soft tissue density mass 63 x 39 x 27 mm 83 in size seen in left upper the neck in left retro mandibular region beneath left sternomastoid 84 muscle, extending from level of below left parotid gland down to below mandibular angle. It 85 was vascular mass and protruding between ICA and ECA. There was no cervical LAP. The 86 features were CBT.

### 87 2.3. Histopathology

The previous histopathology was done at July 2012. Grossly there was a globular piece of tissue measured 5 x 3 x 2 cm, with a grey brown cut section, also there were three firm grey nodes. Histologically, the sections showed well defined nests of uniform cuboidal cells (Zellballen) with abundant granular basophilic cytoplasm, separated by highly vascularized fibrous septa. There was no mitoses or necrosis seen. The picture was consistent with carotid body tumour CBT. The three LNs showed reactive follicular hyperplasia. The slide review done and give the same result.

### 95 **3. Treatment**

96 At that time, the mass was guite large with size and attached to left common carotid artery. Therefore, surgery was not suitable, because of very high risk for surgical injury to these 97 98 vessels and nerves and she was a recurrent case. Finally, she was referred to our 99 radiotherapy unit for definitive radiotherapy. The radiation technique was 3D-conformal 100 radiotherapy (3D-CRT) with 2 Gy/daily fraction to the total dose of 50 Gray in 25 Fractions. 101 The GTV (gross target volume), which was defined as gross tumor, was shown on contrast 102 CT scan. The CTV (clinical target volume) was the volume including GTV and 1 cm margin 103 around. The PTV (planning target volume) was the volume including CTV and 1 cm margin 104 around. The normal tissue constraint was limited within tolerance dose.

### 105 **3. DISCUSSION**

106

107 Carotid body tumors are rare and uncommon entities may be found in unilateral or both 108 sides of the neck and in both genders at the different rate of frequency, and they belong 109 mostly to a benign group of tumors and their surgical management is technically challenging. 110 The most common presentation in patients with CBTs is a slowly enlarging painless mass in 111 the neck. Locally invasive growth of these tumors subsequently leads to cranial nerve 112 deficits along with compression symptoms like Horner's syndrome, syncope, hoarseness 113 and dysphagia since the carotid body functions as a chemoreceptor organ that is stimulated by hypoxia, hypercapnea, and acidosis, it is involved in the control of blood pressure, heart rate, and respiration [1, 3, 5, 11, 13]. CBDs are slow growing painless masses localized in the neck, anterior to the sternocleidomastoid muscle at the level of the hyoid bone. As the tumour grows, dysphagia, odynophagia, dysphonia, and symptoms due to compression of cranial nerves IX to XII may be seen. The most commonly involved cranial nerve is the vagus, up to one third of all cases will show cranial nerve palsies [3, 5, 8, 11].

US is the first non-invasive procedure which allows seeing that is vascular discrimination between the solid and cystic nature of the mass. Carotid arterial angiography is the most valuable diagnostic technique, it is the gold standard for diagnosis is carotid angiography, which serves both diagnostic and treatment purposes. MRI and CT angiography can demonstrate the extent of the tumor and its relationship to adjacent structures [2, 7, 8].

125 There are many choices of treatment for CBDs including observation, surgery, external 126 beam radiotherapy, and stereotactic radiotherapy. Surgery is the treatment of choice. The 127 local control by surgery alone is approximately 85-100%. Most of the reports demonstrated 128 local control with radiotherapy alone is approximately 80-90% comparable to surgery [10, 11, 129 13]. Treatment with radiotherapy can achieve comparable local control and less morbidity 130 than surgical resection in paraganglioma. Regarding definitive radiation treatment of CBTs. 131 There are many techniques, protocols and radiation dose ranges of treatment. Although 132 stereotactic radiotherapy has been increasingly used and their results have been generally 133 accepted, conventional radiotherapy and 3D radiotherapy are still commonly used in the 134 place where stereotactic radiotherapy is not available. Many reports used a radiation dose of 135 45 Gy in 25 fractions, with a daily dose of 1.8 Gy [3, 5, 6, 12]. Continued follow-up is 136 necessary, however, as recurrence and metastasis may occur years later [12].

#### 137 4. CONCLUSION

CBT is a rare paraganglionic tumour affecting both sex of reproductive age. Treatment of choice is surgery. Radiotherapy is standard treatment in recurrent and inoperable cases. Since late recurrences are known, patients should be adequately need for periodic follow up so that recurrences can be identified early and treatments offered. The limitation of this study is that Immunohistochemistry was not done to support the histological diagnosis and was because the markers for this technique are currently out of stoke in country.

144

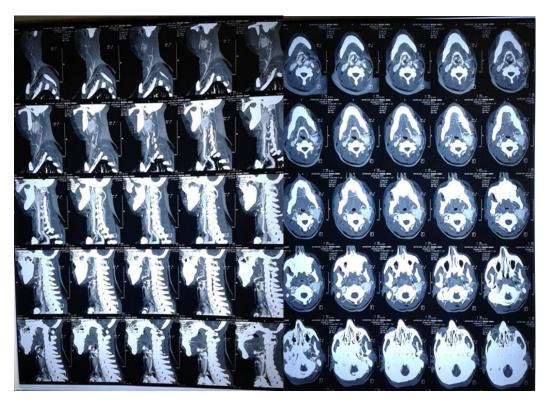

### 

Fig. 1. Head and Neck CT scan (axial and sagittal plan).

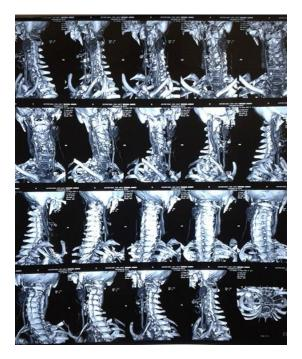

150 Fig. 2. Carotid angiography

### 151 COMPETING INTERESTS

152 Authors have declared that no competing interests exist.

153 154

## 155 CONSENT (WHERE EVER APPLICABLE)

156

157 All authors declare that 'written informed consent was obtained from the patient (or other 158 approved parties) for publication of this case report and accompanying images.

159

### 160 ETHICAL APPROVAL (WHERE EVER APPLICABLE)

161

All authors hereby declare that all experiments have been examined and approved by the appropriate ethics committee and have therefore been performed in accordance with the ethical standards laid down in the 1964 Declaration of Helsinki.

- 165 166 **REFERENCES**
- 167
- Abdulsalam YT. Carotid Body Tumours: A Review. International Journal of Clinical Medicine, 2015. 6:119-13. http://dx.doi.org/10.4236/ijcm.2015.63017.
- Gupta B and Mitra JK. Anaesthetic Management of Chemodectoma Excision. The Indian Anesthetists', Forum [Serial Online]. 2014. www.theiaforum.org.
- Shibuyaa Y, Umedab M and Yoshikawab T, et al. Carotid Body Tumour: Case Report.
   Oral Oncology, 2002 38: 313-317. http://dx.doi.org/10.1016/S1368-8375(01)00057-4.
- Tayyab M, Khan, MR and Sophie Z. Presentation and Management of Carotid Body
   Tumors. Journal of Pakistan Medical Association, (Serial Online), 2003. 53.
   http://www.jpma.org.pk/full article text.php?article id=227
- Wang SJ, Wang MB, Barauskas TM and Calcaterra TC. Surgical Management of Carotid Body Tumors. Otolaryngology Head and Neck Surgery, 2000. 123:202-206. http://dx.doi.org/10.1067/mhn.2000.106709.
- 180 6. Wieneke JA and Smith A. Paraganglioma: Carotid Body Tumor. Head and Neck
  181 Pathology, 2009. 3: 303-306. http://dx.doi.org/10.1007/s12105-009-0130-5.
- Boedeker CC. Paragangliomas and Paraganglioma Syndromes. GMS Current Topics in Otorhinolaryngology, Head and Neck Surgery [Serial Online]. 2011.
   http://www.egms.de/static/en/journals/cto/2012-10/cto000076.shtml.
- O'Neill S, O'Donnell M, Harkin D, Loughrey M, Lee B and Blair P. A 22-Year Northern
   Irish Experience of Carotid Body Tumours. Ulster Medical Journal, 2011. 80: 133-140.
- Patetsios P, Gable DR, Garrett WV, Lamont JP, Kuhn JA, Shutze WP, *et al.* Management of Carotid Body Paragangliomas and Review of a 30-Year Experience.
   Annals of Vascular Surgery, 2002.16: 331-338. http://dx.doi.org/10.1007/s10016-001 0106-8.
- Ferreira J, Canedo A, Braga S, Vasconcelos J, Gouveia R, Martins V, *et al.* Carotid body
   Tumours Resection with Ultrasound Dissector. Chinese Medical Journal, 2013. 126:
   586-588.
- Suarez C, Rodrigo JP, Mendenhall WM, Hamoir M, Silver CE, Grégoire V, *et al.* Carotid
   Body Paragangliomas: A Systematic Study on Management with Surgery and
   Radiotherapy. European Archives of Oto-Rhino-Laryngology, (Serial Online), 2013. 271:
   23-34. http://link.springer.com/article/10.1007/s00405-013-2384-5.
- 12. Gunderson LL and Tepper JE. Clinical Radiation Oncology: Benign diseases, Glomus Tumor or Chemodectoma. 4<sup>th</sup> edt. Elsevier, Inc. 2016.p:1375-6.
- 200 13. Casciato DA and Territo MC. Manual of Clinical Oncology: Miscellaneous Neoplasms, 201 Paragangliomas. 7<sup>th</sup> edt. Lippincott Williams & Wilkins, a Wolters Kluwer business. USA. 202 2012. P:490.

203

### 204 **ABBREVIATIONS**

CBT: carotid body tumour, COPD: chronic obstructive pulmonary diseases, CCA: common carotid artery, ICA: internal carotid artery, ECA: external carotid artery, PG: Paraganglioma, FNA: fine needle aspiration, US: ultra sound, CT: computed tomography, MRA: magnetic resonance arteriography, 3D: three-dimensional, RT: radiotherapy, CBC: complete blood pictures, RFT: renal function tests, LFT: liver function tests, Gy: gray, LAP: lymphadenopathy.

211