

Original Research Article

EXTRACTS OF *AGERATUM CONYZOIDES* L. PROTECTS AGAINST CARBON TETRACHLORIDE – INDUCED TOXICITY IN RATS THROUGH INHIBITING OXIDATIVE STRESS

ABSTRACT

Aims: The present study was aimed at investigating the hepatoprotective activities of 50% hydroethanolic leave extracts of the *Ageratum conyzoides* and fractions on carbon tetrachloride - induced hepatotoxicity in rats.

Study design: A total of 30 Sprague Dawley rats were used in this study with six groups.

Place and Duration of Study: Sample: Department of Biochemistry and Biotechnology, College of Science, Kwame Nkrumah University of Science and Technology, between April 2016 and July 2017

Methodology: Extracts were characterized by basic phytochemical screening, FTIR, GC-MS, DPPH and Folin-Ciocalteu assays. Hepatoprotective activities was assessed using the CCl₄ model (1 ml/kg) and extracts tested at 250 mg/kg bwt and Silymarin (100 mg/kg bwt). Serum liver and kidney function, as well as antioxidant enzymes (SOD, CAT, GSH, MDA and MPO) in homogenate were assayed. Histological examinations were made on the livers and kidneys.

Results: Results showed the extract treatments resulted in significant increase in SOD, CAT and GSH levels and a significant decrease in MDA and MPO level against CCl₄ both in liver and kidney as well as the restoration of kidney and liver function to near normal levels. Biochemical data was corroborated by histological observations.

Conclusion: The present investigation suggests that *A. conyzoides* crude extract possesses remarkable hepato- and nephroprotective properties and this can be attributed to the inhibitory effect on oxidative stress.

Keywords: *Ageratum conyzoides*; hepatoprotective; nephroprotective; SOD, MPO

1. INTRODUCTION

Liver, an important organ in the human body is responsible for metabolism and excretion. It is responsible for metabolism of carbohydrate, protein, fat and detoxification unwanted substance from the body¹. Viral infection, immune system abnormality, and cancer are considered to directly or indirectly result in liver diseases. Free radicals, in the form of reactive oxygen species², appear to be one of the fundamental mechanisms underlying this disease³. According to the World Health Organization⁴, 46% global diseases recorded are of liver origin and about 35 million people worldwide die of such diseases⁵.

In recent years, liver diseases have increased rapidly⁶. In addition, its development has also become a global issue and their treatment and management mostly result in more economic problems, especially in the African population. Many side effects are also related with synthetic drugs used in the treatment of hepatic disorders. There is therefore the need to explore other natural products of plant origin for their hepatoprotective effect and further evaluate their modulatory effect on endogenous liver antioxidant enzymes. Traditional herbal plants have been used for various disease

treatment for several years due to their low toxicity factor, thus resulting in a lower side effects. Many drugs currently available were derived from medicinal plant either directly or indirectly. Global interest in natural therapies and alternative medicines has made scientists and researchers to pay much attention to traditional medicine, especially in Africa. Hence, it has become necessary to presently investigate *A. conyzoides* for its hepatoprotective, antioxidant and phytochemical constituents.

Ageratum conyzoides is herbal plant belonging to the Asteraceae family. It's described as an invasive weed in many regions and commonly known as billy goat weed. In Nigeria, especially among the Yoruba natives of south-western Nigeria, it is referred as 'imiesu'⁶, in Brazil as 'catingo do bode'⁷, and in Ghana as 'adwowakuro' by Akans, 'efoe momoe' by the Fantes, and 'gu-akuro' by the Asantes. Its antioxidant, insecticidal, anti-inflammatory, gastroprotective, haemostatic and analgesic properties have also been reported⁸. Studies on the plant specie from Ghana have been demonstrated to contain terpenoids, tannins and coumarins and exhibited significant inhibitory activity against leukemic (Jurkat) and prostate (LNCap) cell lines⁹. Many different bioactive principles have also been identified and isolated in *A. conyzoides* such as kaempferol and glycoside (rhamnoside), quercetin, scutellarein and ageratochromene derivatives¹⁰. A novel methoxy-flavone have also been isolated and demonstrate to induce caspase-3 and 7 activations in Jurkat cells¹¹.

In the present study, we assessed the *in vivo* protective activity of hydroethanolic crude extracts as well as solvent fractions of the leaves of *A. conyzoides* on both the liver and kidney tissues of rats.

2. MATERIAL AND METHODS

2.1 Reagent

Solvents of analytical grade were obtained from Merck and Aldrich. All chemicals for antioxidant studies including Silymarin were purchased from Sigma-Aldrich, Germany. Chemicals for biochemical determination were also purchased from Fortress Diagnostics, UK. All experiments were conducted at the Department of Biochemistry and Biotechnology, Central Laboratory, Department of Physiology, SMS all at KNUST, Kumasi-Ghana.

2.2 Plant Material

A. conyzoides leaves were handpicked from the land around Atwea Mountain, Ashanti region, Ghana. The plant samples were authenticated based on a voucher specimen from Acheampong et al.⁹ study (KNUST/HMI/2014/WP005) deposited at the herbarium of the Department of Pharmacognosy, KNUST, Kumasi. Preparation of the plant samples was done only on the leaves. They were washed with water three times and air-dried at room temperature for duration of two weeks. The dried samples were pulverized using a grinding mill (Christy Lab Mill, England).

2.3 Extraction and fractionation of the plant material

One hundred gram of powdered sample of *A. conyzoides* leaves were macerated using 1000 ml of 50% hydroethanolic solution. It was shaken continuously with a shaker (Gallenkamp, England) for 24 hours at 25 °C. The supernatant was filtered by centrifugation for 20 minutes at a speed of 1106 x g at room temperature. The residue was reextracted and supernatants were pooled together and concentrated at 50 °C using a rotary evaporator (Buchi R- 205, Switzerland). Extract was freeze dried (Labconco, England) and designated as *A. conyzoides* crude extract.

A mass of 15 g of hydroethanolic crude leaf extract was dissolved in 150 ml of ethanol: water (50:50) mixture and successively partitioned with ethyl acetate and finally with methanol. For each fractionation step, extraction was performed twice with 300 ml of the solvents. The remaining portion was designated as hydro (water) fraction. The fractions were then concentrated under reduced pressure using a rotary evaporator (at temperatures of 69°C, 77°C and 79°C respectively). Ethyl acetate and methanol fractions were air-dried at a temperature of 25 °C while the hydro fraction was freeze dried.

2.4 Qualitative phytochemical screening

Methods described by Ayoola *et al.*¹² was used in determining the phytochemicals of the crude extract and its fractions with a slight modification. Phytochemicals analysed included terpenoids, saponins, tannins, alkaloids, flavonoids, glycosides, and phytosterols.

2.4 In vitro Antioxidant Activity

The free radical scavenging activity was assessed using the DPPH assay as described by Brand-Williams *et al.*¹³. Extracts were prepared by dissolving 10 mg in 1 ml of respective solvents followed by serial dilution to obtain concentration range of 0.156–10 mg/ml. Also, stock solution of 10 mM ascorbic acid was prepared by dissolving 2.2 mg in 1 mL distilled water while 0.5 mM DPPH was prepared using 3 mg in 15 mL absolute methanol. Prepared solutions were vortexed to ensure complete dissolution. DPPH solution was kept in a dark immediately to prevent photo-bleaching in light.

The reaction was made in a 96 well plate and made up of 100 μ L of 0.5 mM DPPH, and 100 μ L of each concentration of the test sample. The standard, ascorbic acid, was used at a concentration range of 0.156–10 mM in distilled water. The solvents, methanol, ethyl acetate, and distilled water were used as blanks. Triplicate experiments were performed. The plates were covered with aluminium foil, shaken gently and kept in the dark for 20 minutes after which the absorbance was read on a Tecan-PC infinite M200 Pro Plate reader (Austria), at a wavelength of 517 nm. Percentage scavenging activity was determined. The mean percentage antioxidant activity for the triplicate experiment was plotted for the standard and samples and their effective concentration at 50% (EC₅₀) values calculated.

The total phenolic content was assayed using modified method previously described¹⁴. Absorbance was read at 750 nm using microplate spectrophotometer. The total phenolic content of each extract of *A. conyzoides* was calculated from the calibration curve of the gallic acid ($y = 0.0134x - 0.0003$, $R^2 = 0.9986$) and expressed as gallic acid equivalents (GAE).

2.5 FT-IR analysis

Fourier transform infrared spectrophotometer (FTIR, PerkinElmer, USA) was used to identify the various chemical bond available in the compounds. 10 mg each of dried extracts were encapsulated in 100 mg of KBr pellet, to prepare translucent sample disc. Using a scan range from 400 to 4000 cm^{-1} with a resolution of 4 cm^{-1} , the powdered sample of each extract was loaded in FTIR spectroscope and readings taken.

2.6 GC-MS analysis

GC-MS analysis on fractions was performed using a PerkinElmer GC Clarus 580 and a Gas Chromatograph interfaced to a Mass Spectrometer PerkinElmer (Clarus SQ 8 S) equipped with Elite-5MS (5% diphenyl/95% dimethyl poly siloxane) fused capillary column (30.0m $\times$ 250 μ m). For GC-MS detection, an electron ionization system was operated in electron impact mode with an ionization energy of 70 eV. Helium gas (99.999%) was used as a carrier gas at a constant flow rate of 1 ml/min, and an injection volume of 1 μ l was employed. The injector temperature was maintained at 250 °C and the ion-source temperature was 150 °C¹⁵. The oven temperature had an initial temperature of 40°C for 3 minutes followed by an increase of 5°C/minute to 280°C. Mass spectra were taken at 70 eV; a scan interval of 0.5 s and fragments from 45 to 450 Da. The solvent delay was 0 to 2 minutes, and the total GC/MS running time was 51 minutes. The mass-detector used in this analysis was Turbo-Mass, and the software adopted to handle mass spectra and chromatograms was a Turbo-Mass version 6.1.0. Interpretation on mass-spectrum GC-MS was conducted using the database of National Institute Standard and Technology (NIST) having more than 62,000 patterns¹⁶.

2.7 Evaluation of Hepatoprotective Activity

A total of 30 animals were used in this study with six groups (five animals in each group) using methods previously describe by Arthur *et al.*¹⁷. Animals in Group I served as the control and received 1 ml/kg normal saline throughout the study. CCl₄ was administered to animals in Group II to Group VI on the 2nd and 3rd day of experiment. Group II animals were maintained as CCl₄ control without any treatment, while group III animals were pre-treated with 100 mg/kg of silymarin. Group IV, V and VI animals were pre-treated with 250 mg/kg each with the crude extracts, methanol and hydro fraction extract respectively. Treatment was performed through oral administration from day 1 to 7 with a concurrent administration of CCl₄ (1 ml/kg b.wt) on the 2nd and 3rd day. The doses for the extract was selected based on subchronic toxicity assessment of crude extract of *A. conyzoides* that established 250 mg/kg as the safest dose¹⁸.

2.7.1 Assessment of hepatoprotective activity

All animals were sacrificed on the 8th day following an overnight fasting. Animals were exposed to ether anaesthesia. Incisions were quickly made in the neck region of the animals and blood samples collected from the heart into gel activated tubes for biochemical analyses which included ALT, AST, ALP, GGT, bilirubin (total and direct), total cholesterol, triglycerides, urea and creatinine. All biochemical analyses were performed using Fortress Diagnostics Reagents (UK) following manufacturer's instructions. All measurements were performed using Response 920 fully Automated Biochemistry Analyzer. Livers and kidneys of sacrificed animals were excised, washed in buffered saline, blotted dry and weighed to obtain the absolute organ weights (AOW). The relative weights (ROW) were calculated using the formula:

$$ROW = 100\% \times \frac{AOW}{Weight\ at\ Sacrifice}$$

2.7.2 Histopathology Analysis

A piece of liver and kidney tissues were preserved for 24 hours in a 10% formalin solution. Livers were processed for histological examination and stained with haematoxylin and eosin. Histograms were taken and analysed by a pathologist. Scoring of specimens were done after evaluating five microscopic areas of the tissue. Liver and kidney injuries were classified based on the following criteria: vascular congestion, lobular inflammation, glomerulosclerosis, tubular hyalinization, cellular degeneration and tubular necrosis and fibrosis.

2.8 Antioxidant enzyme in liver and kidney samples

4.5 ml of TNG buffer at pH of 7.4 was added to 0.5 g organ sample and homogenized. The homogenized sample was then centrifuged at 4000 x g for 20 minutes in a refrigerated centrifuge and supernatant preserved for antioxidant enzyme analysis. Microtiter plate reading (Synergy H1 Reader, USA) was performed thrice for each sample.

Malondialdehyde (MDA) is mostly involved in thiobarbituric acid (TBA) assay to indicate the presence of PUFA oxidative damage. Method described by Hegde and Joshi¹⁹ was used to determine the levels of MDA formed. Catalase (CAT) has the potential to hydrolyse H₂O₂ and hence prevent the formation of chromate acetate by H₂O₂. CAT was determined by method described by Sinha²⁰. Superoxide dismutase (SOD) prevents the autoxidation of adrenaline to adrenochrome. Activity of SOD was also measured as unit activity of SOD per mg protein by methods described by Misra and Fridovich²¹. Methods described by Elman²² was used to determine the level of reduced glutathione (GSH). GSH concentration was determined using the curve $y=0.0004x+0.0026$, where x is the absorbance at 412 nm and y the concentration of GSH at $\mu\text{mol/mg}$ protein. O-dianisidine method by Şenoğlu *et al.*²³ was used to determine the MPO enzyme concentration and absorbance read at 460 nm. Method described by Lowry *et al.*²⁴ was slightly modified for the determination of total protein content in the samples using bovine serum albumin standard curve.

2.7 Statistical analysis

GraphPad Prism 5 for Windows was used to analyse the data. Results were expressed as the mean $\pm$ standard error mean (SEM). Data were assessed by one- way analysis of variance followed by Newman–Keuls multiple comparison test. Values for which $P < 0.05$ were considered as statistically significant. The percent protection was calculate using the principal indices of liver protection (ALT, ALP, GGT, Bilirubin, ROW) and kidney protection (Urea, Creatinine and ROW) using the formula:

$$\% \text{ Protection} = \frac{\text{Value of CCl}_4 - \text{Value for Test}}{\text{Value of CCl}_4 - \text{Value for Silymarin}}$$

3.0 RESULTS

3.1 Qualitative Phytochemical Constituent of *A. conyzoides* crude extract and fractions

The presence of various phytochemicals was determined in the 50% hydroethanolic crude extracts of *A. conyzoides* and its fractions. Most phytochemicals were found to be abundant in the crude extract with the ethyl acetate fraction having the least phytochemicals. Table 1 shows the phytochemicals constituents in the extracts.

3.2 In vitro DPPH scavenging activity

Table 2 shows the results of the DPPH scavenging assay. The crude extract scavenged DPPH radicals more strongly with EC_{50} value of 0.14 mg/ml, followed by the hydro fraction (0.20 mg/ml). Ethyl acetate fractions had the weakest activity.

3.3 Total phenol content

Table 3 shows the total phenol contents expressed as gallic acid equivalent (mg/g GAE).

3.4 FTIR Spectroscopic Analysis

When the samples were passed into the FTIR, the functional groups of compounds present were separated based on their peak ratio. The identified functional groups include alcohol, phenol, aldehydes, aromatics, alkyl halide, alkanes, carbonyls, carboxylic acids, alkenes and alkynes.

3.5 GC-MS Spectra Analysis of Extracts

Various compounds were found in the crude extract and its hydro and methanolic fractions. The presence of these compounds was seen to play key roles in the pharmacological functions of the plants. These compounds were determined based on the NIST database which displayed all the suggested compounds present in the plant. The identified compounds included phenol, cyclotasiloxane, dodecanol, oleic acid, hexadecanoic acid, dimethyl sulfoxide, benzene, cholest-7-en-3-one, erucic acid, glycidol stearate and 2-pentadecanone.

3.6 Effect of treatment on organ weight

Figure 1 shows the absolute and relative weights of liver and kidneys of sacrificed animals. CCl_4 treatment resulted in significant increases in absolute liver and kidney weight. Crude extract prevented this increase and restored organ weights to near normal levels.

3.7 Effect of treatment on Serum Biochemistry

The biochemical profiles of the treated animals were determined as presented in Figure 2 and 3. The levels of liver biomarkers (AST, ALT, GGT, ALP and Bilirubin) of treated animals were determined. The extent of kidney damage of treated animals were determining by measuring the levels of Creatinine and Urea. CCl₄ treatment resulted in significant increase ($p<0.001$) in ALP, GGT and Bilirubin levels against the normal. Extract treatment results in decreases in these parameters to near normal. The increase in creatinine levels due to CCl₄ treatment were also restored to near normal ranges. Total cholesterol levels in CCl₄ and methanol groups were elevated while crude and hydro fraction and silymarin had no effect.

3.8 Percentage Protection of silymarin and *A. conyzoides* extracts

Figure 4 shows the percent protection of silymarin, crude extract, hydro and methanol fractions of *A. conyzoides*. These data were calculated using the principal indices of liver protection (relative liver weight, ALT, ALP, GGT and Bilirubin) and kidney protection (relative kidney weight, Creat and Urea). Crude extract offered better protection to CCl₄ induced liver damage comparable to standard silymarin. Methanol extract did not offer any significant protection.

3.9 Histopathology Examination

Animals in the normal group showed regular cellular structure of the liver when observed under microscope. CCl₄ treated group showed ballooning of hepatocytes, moderate congestion and moderate necroinflammation of the liver. Fibrosis with architectural distortion of the liver was also observed in this group. Mild lobular active inflammation was observed in the liver of animals with Silymarin treatment. Animals treated with *A. conyzoides* crude extract showed congestion of portal tract with no significant inflammation in the liver. Group treated with hydro fraction of *A. conyzoides* also showed lobular inflammation of the liver with focal interface hepatitis, however no fibrosis was observed. Methanol fraction treated group showed mild portal congestion of the liver without evidence of necrosis (Figure 5 A-F).

For histological observation of kidney cells, normal group showed no pathological changes. CCl₄ treated group showed tubular hyalinization, glomerulosclerosis, with interstitial inflammation of kidney. Congestion and mild interstitial inflammation of the kidney was observed in animals with Silymarin treated group. Animals treated with CCl₄ and crude extract group showed no inflammation or congestion in their kidney. Mild interstitial inflammation was observed in the kidneys of rats treated with hydroethanolic and methanol fractions (Figure 6 A-F).

3.10 Effect of treatment on Liver and Kidney Antioxidant Enzymes

Antioxidant enzymes serves as biomarkers in monitoring the levels of ROS presence in the body. Essential antioxidants enzymes such as catalase (CAT), superoxide dismutase (SOD) and reduced glutathione (GSH) were determined in the study. Also, the levels of peroxidative products, myeloperoxidases (MPO) and malondialdehyde (MDA) were also assessed. CCl₄ administration resulted in significant decreases ($p<0.001$) in CAT, SOD and GSH levels and increases in MPO and MDA levels. Silymarin and extract treatment restored these to near normal levels. The crude *A. conyzoides* was observed to be most protective (Table 4).

Table 1 Phytochemical constituents of *A. conyzoides* crude extract and fractions

Phytochemicals	Crude extract	Ethyl acetate	Methanol	Water
Alkaloid	+	-	+	+
Flavonoid	+	-	+	+
Terpenoid	+	-	+	+
Tannins	+	+	-	-
Saponin	+	+	+	+
Phytosterol	+	+	-	+

Glycosides	+	+	+	+
------------	---	---	---	---

(+) presence; (-) absent

Table 2 DPPH scavenging activity (EC₅₀) values of standard ascorbic acid and extracts

Sample	EC ₅₀ (mg/ml) n = 3	P value
Crude	0.14 ± 0.01	0.00
Water	0.20 ± 0.04	
Methanol	3.56 ± 2.67	
Ethyl acetate	> 5	
Ascorbic acid	0.18 ± 0.06	

Table 3 Total phenolic content of standard and extracts

Sample/standard	TPC (mg/g GAE) n = 3	P value
Crude	7845.59 ± 17.33	0.00
Hydro	7605.63 ± 10.22	
Ethyl acetate	6009.39 ± 9.73	
Methanol	5842.46 ± 11.17	

Table 4 Effect of treatment on liver and kidney antioxidant enzymes and lipid peroxidation

	SOD (U/mg Protein)	CAT (U/mg Protein)	GSH (μmol/mg Protein)	MPO (U/mg Protein)	MDA (mmol/mg Protein)
Liver					
Normal	4.04±0.27	68.53±1.18	382.7±2.68	126.4±2.48	183.1±4.64
CCl ₄	1.65±0.10***	28.12±0.26***	213.0±1.28***	474.1±6.64***	268.7±5.32***
Silymarin	3.59±0.17***	72.81±1.44***	358.4±1.99***	348.1±7.08***	196.0±1.73***
Crude	4.12±0.05***	62.82±0.38***	378.4±3.81***	298.0±13.91***	185.9±8.47***
HE	3.71±0.19***	53.27±1.51***	267.9±0.38***	438.3±5.45***	248.3±6.36***
MetOH	1.64±0.17***	62.01±0.76***	304.0±1.10***	386.1±6.43***	243.2±4.57***
Kidney					
Normal	3.74±0.01	33.98±0.56	96.12±0.52	50.29±1.55	12.17±0.93
CCl ₄	1.59±0.13***	14.15±0.58***	46.90±0.81***	120.8±6.25***	50.88±2.25***
Silymarin	3.56±0.00***	33.45±1.23***	85.97±2.28***	81.29±2.94**	6.42±1.88***
Crude	2.97±0.01**	34.16±0.27***	115.4±0.54***	90.72±1.71**	13.51±1.21***
HE	2.31±0.15**	17.67±0.34*	72.83±0.49***	114.1±5.34***	40.40±1.48***
MetOH	2.31±0.02**	15.26±0.34	56.10±0.12***	86.75±2.20**	47.14±0.40***

Each value represents a mean of 5 animals. *p<0.05, **p<0.01, ***p<0.001 against normal; +p<0.05, ++p<0.01, +++p<0.001 against CCl₄ group

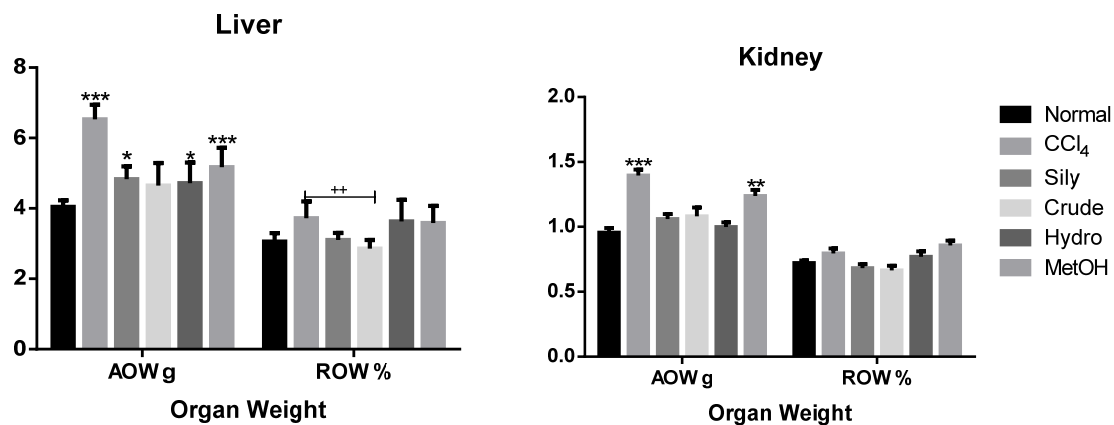

Figure 1. Effect of treatment on liver and kidney weight. Each column represents a mean±SEM of 5 animals. *p<0.05, **p<0.01, ***p<0.001 against normal; ++p<0.001 against CCl₄

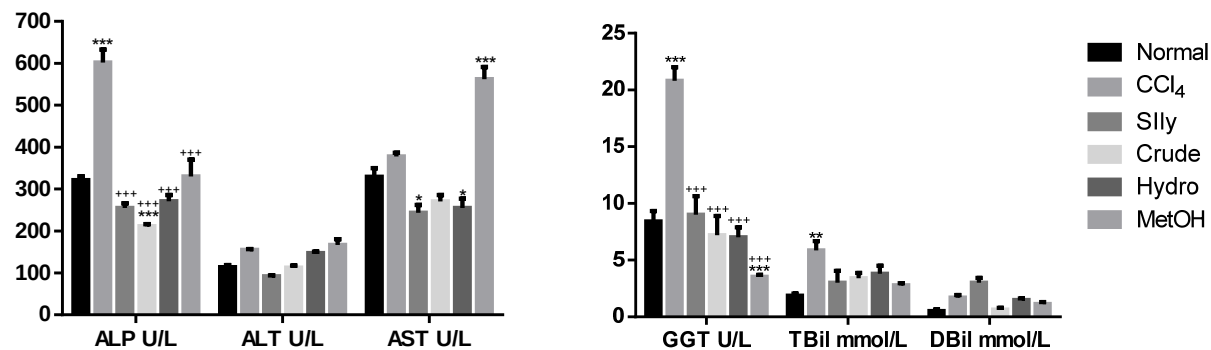

Figure 2. Effect of treatment on liver markers of rats. Each column represents a mean±SEM of 5 animals. *p<0.05, **p<0.01, ***p<0.001 against normal; ****p<0.001 against CCl₄

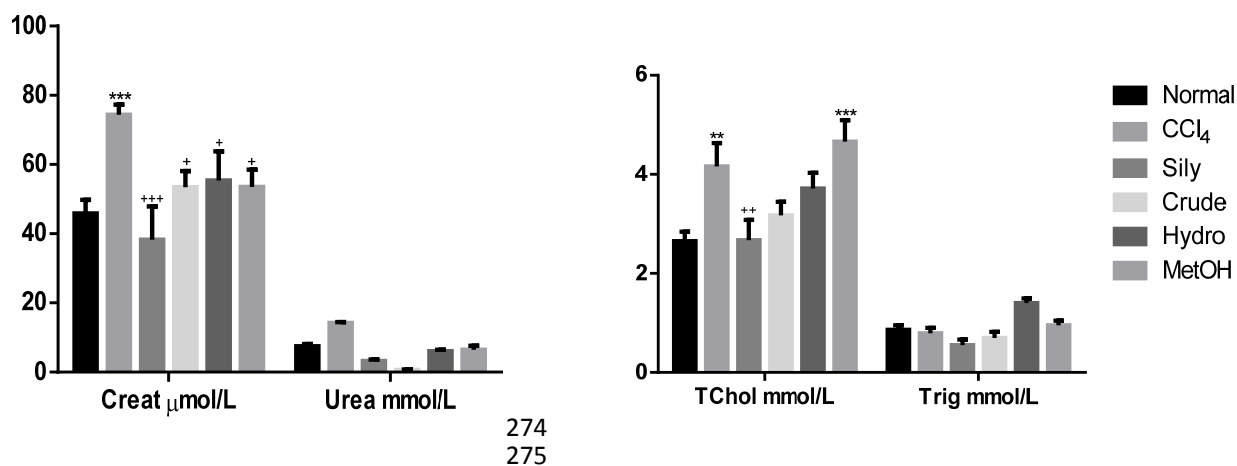

Figure 3. Effect of treatment on kidney (Creatinine and Urea) and Lipid profiles (TChol and Trig) of rats. Each column represents a mean $\pm$ SEM of 5 animals. ***p<0.001 against normal; +p<0.05, ***p<0.001 against CCl₄

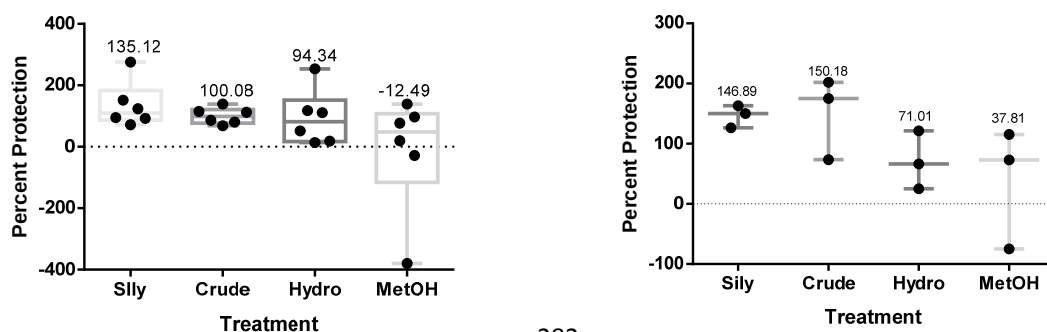

Figure 4. Percent Liver Protection of Silymarin and *A. conyzoides*



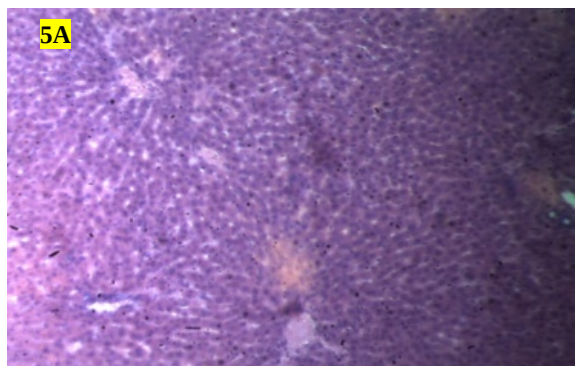

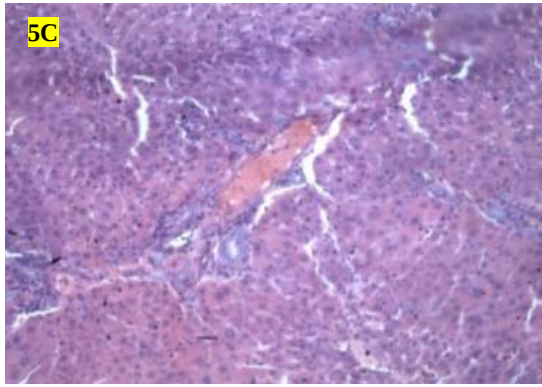

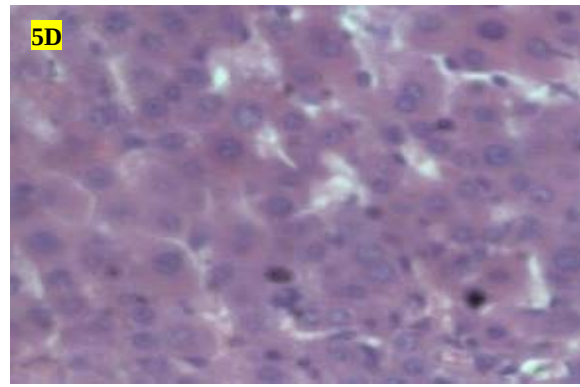

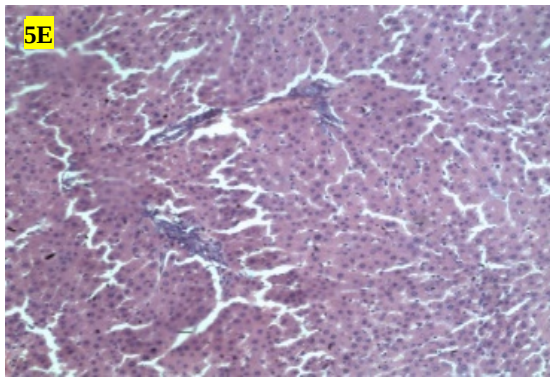

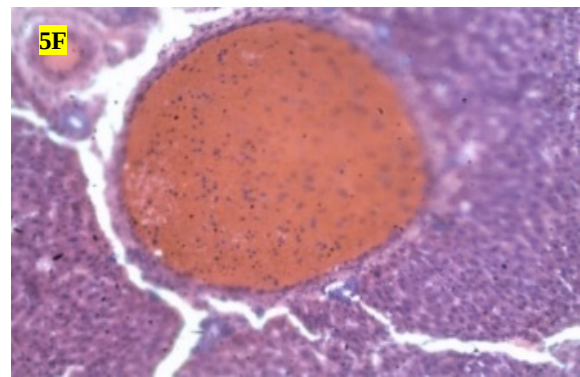

Figure 5 (5A – 5F)). Effect of treatment on liver histology. **5A**- Normal group showing no morphological changes; **5B**-CCl₄ group showing ballooning of hepatocytes, moderate congestion, and moderate necroinflammation with bridging fibrosis; **5C**-Silymarin group showing mild lobular active inflammation; **5D**-Crude extract group showing congestion of portal tract, no significant inflammation; **5E**-Hydro fraction treated group showing Lobular inflammation with focal interface hepatitis / Stage 1 fibrosis; **5F**-Methanolic fraction treated group showing mild congestion, no inflammation.



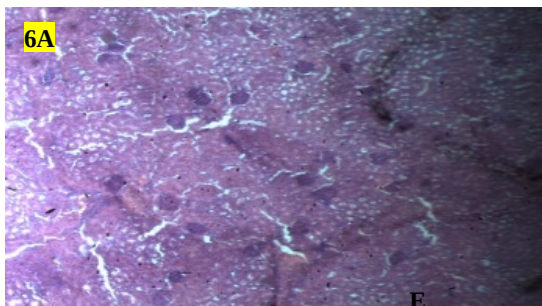

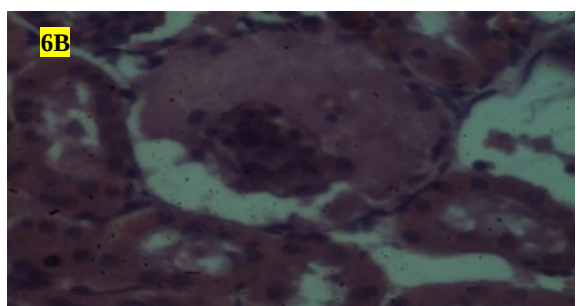

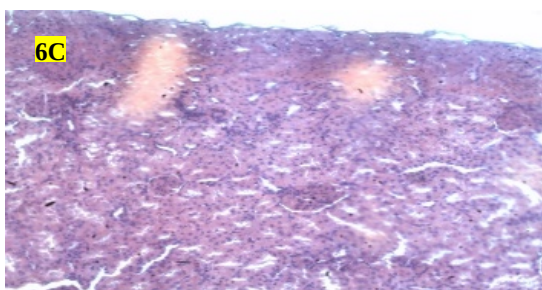

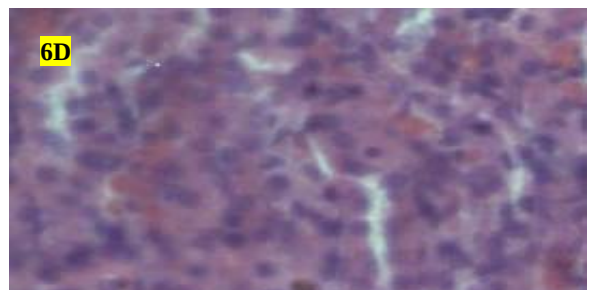

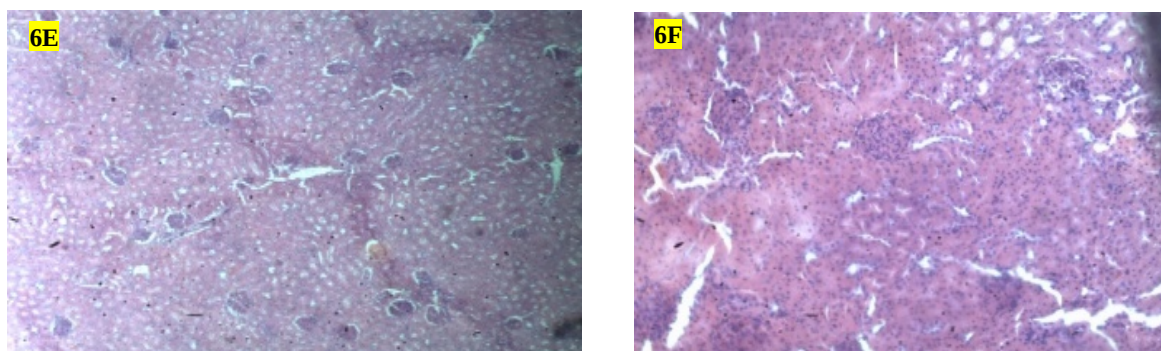

Figure 6 (6A-6F). Effect of treatment on kidney histology. **6A**-Normal group showing no morphological changes; **6B**-CCl₄ group showing Tubular hyalinization. Glomerulosclerosis. Interstitial inflammation; **6C**-Silymarin group showing Congestion, mild interstitial inflammation; **6D**-Crude extract group showing no inflammation or congestion; **6E**-Hydro fraction treated group showing mild interstitial inflammation; **6F**-Methanolic treated group showing no congestion or inflammation.

4.0 DISCUSSION

Activity of antioxidants were expressed in EC₅₀, which measures the concentration (µg/ml) of extracts that could scavenge 50 % of DPPH radicals. The EC₅₀ of crude extract of *A. conyzoides* was found to be 0.14±0.010 mg/ml, which is almost the same as ascorbic acid (0.18±0.06, Table 2). Phenolic compounds were present in the crude extract and all the fractions, with the highest TPC reported in the crude extract and lowest recorded in ethyl acetate fraction. In this study, the antioxidant activity of *A. conyzoides* crude extract and its fractions correlated partly with the total phenolic contents. The high phenolic content supported the antioxidant properties of the extracts, its ability to neutralize and scavenge free radicals. This is confirmed by observations of Acheampong *et al.*⁹ who reported the antioxidant properties of hydroethanolic extract of *A. conyzoides* and suggested phenol and flavonoids to be responsible for such effect. This was further confirmed by FTIR analysis that showed the presence of phenols, alcohols and aromatics. These compounds are known scavengers of free radicals with various associated medicinal benefits including anticancer²⁵, enhancing male fertility²⁶ and improving cardiovascular health²⁷.

In the present studies pre-administration of animals with *A. conyzoides* before CCl₄-induced toxicity resulted in a significant protection against elevated marker enzymes. Elevation in serum liver marker enzymes and bilirubin following CCl₄ administration is indication of liver damage²⁸. Administration of CCl₄ to rats in the studies caused significant increase in the weight of the liver and kidney significantly (Figure 1). In most cases, liver and kidney weight are expected to increase in due to hypertrophy of the tissues following CCl₄ treatment²⁹. The cellular integrity and normal functioning of the liver was determined by the concentration of ALT, AST, GGT, ALP and bilirubin in the blood serum^{30,31}. The levels of serum liver enzymes (ALT, AST and GGT) and bilirubin increased significantly in the group treated with CCl₄, thus the presence of CCl₄ was suggested to damage the liver causing these liver enzymes to leak into the blood serum³². This agrees with findings by LeSage *et al.*³³ in a similar investigation. Serum transaminases level of rat treated with crude extract and fractions after CCl₄ induction were observed to have significantly reduced. The pretreatment of animals with extracts was purposely to condition the hepatocytes to accelerate the regeneration of parenchymal cells, hence avoiding or decreasing the leaking of liver enzymes into blood serum through the protection of membrane. High liver protection was seen in the group treated with the crude extract (Figure 4). The two fractions, hydro and methanolic, also demonstrated hepatoprotective effect against CCl₄.

Silymarin is a popular drug for patients known to have hepatotherapeutic and anti-fibrotic properties³⁴. In many research, it has been proven to have a low bioavailability³⁵. The hepatoprotective potential demonstrated by the crude extract and hydro fraction at 250 mg/kg dose respectively were comparable to silymarin on CCl₄-induced liver injury rats with altered levels of biochemical indicators returning to near normal levels.

Liver cirrhosis is characterized by abnormal changes in the liver lobular structure, occurrence of fibrosis and hepatic parenchyma lesion³⁶. Results from histological findings proved that crude extract of *A. conyzoides* positively affected the liver's structural recovery in CCl₄-induced liver cirrhosis in rats (Figure 5). No fibrosis with architectural distortion of the liver was significantly observed in the group treated with hydro fraction of the plant extract. The severe changes caused by CCl₄ in the liver of rats were eventually treated by *A. conyzoides* which corroborated with biochemical observations.

Furthermore, nephroprotective activities of crude extracts of *A. conyzoides* and its fractions were determined by measuring serum levels of creatinine and urea (Figure 3). Usually, increase in these markers are possible indication for renal injury³⁷. In the current study, significant increases in creatinine and urea levels were observed in the CCl₄ only group as compared to the normal group (Figure 3). These were corroborated by the histological finding which showed tubular hyalinization, glomerulosclerosis, with interstitial inflammation of kidney in the CCl₄ only group (Figure 6B). However, daily pre-treatment of rats with crude extract of *A. conyzoides* for 7 days showed the nephroprotective activity against CCl₄ renal injury, with histology showing no inflammation or congestion, with a significant decreased in creatinine and urea levels. The two fractions were also seen to have moderate nephroprotective effect against CCl₄ renal injury rat.

In the present investigation, significant changes were observed in SOD, CAT, GSH, MPO and MDA after treatment with CCl₄, thus suggesting high oxidative damage in the liver. SOD was reported by Raj Kapoor *et al.*³⁸ as an important enzyme in the enzymatic antioxidant defence system. Report from Palanivel *et al.*³⁹ suggested that *P. aculeate* caused a significant increase of SOD activity in the hepatic cells and this resulted in a reduction of reactive free radical and thus oxidative injury to the liver. In the current study, enzyme activity of SOD was significantly reduced in both the liver (1.65 ± 0.14 U/mg) and kidney (1.59 ± 0.16 U/mg) of CCl₄ only group compared with normal (liver: 4.04 ± 0.23 U/mg; kidney: 3.74 ± 0.04 U/mg; Table 4). However, treatment with the crude extract of *A. conyzoides* normalized the SOD enzyme activity, thus showing no significant difference in both organs when compared to normal group. The hydro and methanol fractions also showed significant increases in SOD enzyme activity, however no significant change was observed in liver with methanolic fraction treatment.

Administration of 250 mg/kg of crude extract and fractions of *A. conyzoides* increased the level of CAT similar to that produced by the standard silymarin (Table 4). Treatment with CCl₄ resulted in a significant reduction in CAT activity for both tissues. In the liver, treatment with crude extract of *A. conyzoides* and fractions reported a significant increase in CAT enzymatic activity when compared to CCl₄ only group, however in the kidney, only the crude extract recorded a significant increase in CAT activity.

Administration of crude extract of *A. conyzoides* resulted in significant ($P < 0.001$) increase GSH level in both liver and kidney, however decreased GSH level in CCl₄ only group was associated with an enhanced lipid peroxidation (Table 4). In the study, rats in CCl₄ only group were seen to have elevated levels of MPO activity (Table 4), an index of hepatic infiltration⁴⁰. Pre-treatment with *A. conyzoides* crude extract significantly reduced the level of hepatic MPO activity in both the kidney and liver induced by CCl₄, thus preventing neutrophils infiltration into both tissues. Elevated level of MDA was observed in the rats intoxicated with CCl₄, however treatment with *A. conyzoides* crude extract significantly reduced the levels (Table 4). Its free radical scavenging property was suggested to be the allotting factor for MDA level reduction⁴¹.

It is suggested that the observed hepato- and nephroprotective effect of *A. conyzoides* against CCl₄ induced damage in rats is due to its *in vitro* and *in vivo* antioxidant properties as corroborated by the EC₅₀ values and TPC as well as the improved antioxidant enzymes (SOD, CAT, MPO, and GSH). This confirms the reports from literature showing protective effects of medicinal plants mediated through their antioxidants properties due to the high levels of flavonoids and alkaloid⁴². According to Khan *et al.*⁴³, saponins have also been recorded to protect the kidney and liver against CCl₄ intoxication. Hydroethanolic crude extract of *A. conyzoides* has also been reported to contain alkaloids, saponins, flavonoids and other active phytochemicals⁹. Based on the reported facts, it is possible the alkaloid, flavonoid and saponin phytochemicals present could be responsible for the hepato- and nephron-protective effect of *A. conyzoides*.

5.0 CONCLUSION

Data from this study suggested that crude ethanolic leaves extract of *A. conyzoides*, as well as, its hydro fractions had hepato- and nephron-protective properties, increasing the level SOD, CAT and GSH enzyme activity after treatment with CCl₄ which had been recorded to cause damage to tissue after exposure. Phytochemicals such as alkaloid, phenolic compounds and flavonoids were suggested to partly contribute to the plant's hepatoprotective and nephroprotective effects.

The plants could therefore be considered as an alternative source for management of liver diseases usually caused by free radicals. Further investigation is needed to identify the most active components allotting to the hepatoprotective effects.

CONSENT

It is not applicable.

ETHICAL APPROVAL

Study was approved by the Animal Research Ethics Committee of KNUST, Kumasi, Ghana. All animal experiments were conducted according to internationally approved protocols.

REFERENCES

1. Opoku AR, Ndlovu IM, Terblanche SE & Hutchings AH, In vivo hepatoprotective effects of *Rhoicissus tridentata* subsp. *cuneifolia*, a traditional Zulu medicinal plant, against CCl₄-induced acute liver injury in rats. *South African Journal of Botany*, 73 (2007) 372.
2. Rasool M, Saleem AMS, Ansari A, Iqbal J, Asif M, Kamal MA, Al-Qahtani MH, Karim S, Assessment of circulating biochemical markers in mice receiving cinnamon and glycyrrhizin under carbon tetrachloride induced hepatic injury. *Proc. Natl. Acad. Sci., India, Sect. B Biol. Sci.* (2017). <https://doi.org/10.1007/s40011-017-0920-6>
3. Rice-Evans C, Miller N & Paganga G, Antioxidant properties of phenolic compounds. *Trends in Plant Science*, 2 (1997) 152.
4. World Health Organization, Global health risks: mortality and burden of disease attributable to selected major risks. *World Health Organization*. 2009.
5. Murray CJ & Lopez AD, Global health statistics: a compendium of incidence prevalence and mortality estimates for over 200 conditions. *Harvard School of Public Health*, 1996 (Available at <http://www.who.int/iris/handle/10665/41848>)
6. Palanivel MG, Raj Kapoor B, Kumar RS, Einstein JW, Kumar EP, Kumar MR, Kavitha K, Kumar MP & Jayakar B, Hepatoprotective and antioxidant effect of *Pisonia aculeata* L. against CCl₄- induced hepatic damage in rats. *Scientia Pharmaceutica*, 76 (2008), 203.
7. Dalziel JM, *The useful plants of west tropical Africa*. (The Crown Agents for the Colonies, London) 1937, 52.
8. Nyunai N, Manguelle-Dicoum A, Njifutí N, Abdennebi E. & Gerard C, Antihyperglycaemic effect of *Ageratum conyzoides* L. fractions in normoglycemic and diabetic male Wistar rats. *International Journal of Biomedical and Pharmaceutical Sciences*, 4 (2010) 38.
9. Acheampong F, Larbie C, Appiah-Opong R, Arthur FKN & Tuffour I, In vitro antioxidant and anticancer properties of hydroethanolic extracts and fractions of *Ageratum conyzoides*. *European J Med Plants*, 7 (2015) 205.
10. Kamboj A & Saluja A, *Ageratum conyzoides* L.: A review on its phytochemical and pharmacological profile. *International Journal of Green Pharmacy*, 2 (2008) 59.
11. Acheampong F, Reilley J, Larbie C, Spencer M, Gunderson K, Appiah-Opong R, Howson C, Porier J, Kellie J, Jeliaskova V, Voytek S, Ginsburg-Moraff C, Thibodeaux S, Kubleck J, & Austin S, Methoxyflavone identifies from *Ageratum conyzoides* induces caspase -3 and -7 activations in Jurkat cells. *Journal of Medicinal Plants Research*, 11 (2017) 583.
12. Ayoola G, Coker H, Adesegun S, Adepoju-Bello A, Obaweya K, Ezennia E & Atangbayila T, Phytochemical screening and antioxidant activities of some selected medicinal plants used for malaria therapy in Southwestern Nigeria. *Tropical Journal of Pharmaceutical Research*, 7 (2008) 1019.
13. Brand-Williams W, Cuvelier ME & Berste C, Use of a free radical method to evaluate antioxidant activity. *LWT-Food Sci Technol*, 28 (1995) 25.

14. Ghasemi K, Ghasemi Y & Ebrahimzadeh MA, Antioxidant activity, phenol and flavonoid contents of 13 citrus species peels and tissues. *Pakistan Journal of Pharmaceutical Sciences*, 22 (2009) 277.
15. Pade N, Erdmann S, Enke H, Dethloff F, Dühring U, Georg J, Wambutt J, Kopka J, Hess WR, Zimmermann R, Kramer D & Hagemann M, Insights into isoprene production using the cyanobacterium *Synechocystis* sp. PCC 6803. *Biotechnology for Biofuels*, 9 (2016) 89
16. Ahad A, Mujeeb M, Ahsan H & Siddiqui WA, Nephroprotective potential of *Quercus infectoria* Galls against experimentally induced diabetic nephropathy in rats through inhibition of renal oxidative stress and TGF- β . *Animal Cells and Systems*, 20 (2016) 152
17. Arthur FKN, Woode E, Terlabi EO, & Larbie C, Evaluation of hepatoprotective effect of aqueous extract of *Annona muricata* (Linn.) leaf against carbon tetrachloride and acetaminophen induced liver damage. *Journal of Natural Pharmaceuticals*, 3 (2012) 25.
18. Larbie et al. Acute and subchronic toxicity evaluation of crude extracts of *Ageratum conyzoides*. Unpublished data
19. Hegde K & Joshi AB, Hepatoprotective effect of *Carissa carandas* Linn root extract against CCl₄ and paracetamol induced hepatic oxidative stress. *Indian Journal of Experimental Biology*, 47 (2009) 660.
20. Sinha AK, Colorimetric assay of catalase. *Analyt Biochem*, 47 (1972) 389.
21. Misra HP & Fridovich I, The role of superoxide anion in the autoxidation of epinephrine and a simple assay for superoxide dismutase. *J Biol Chem*, 247 (1972) 3170.
22. Hissin PJ, Hilf R, A fluorometric method for determination of oxidized and reduced glutathione in tissues. *Anal Biochem*, 74 (1976) 214.
23. Şenoğlu M, Kurutaş EB, Altun I, Atli Y, Nacitarhan V. Myeloperoxidase activities in polymorphonuclear leukocytes in lumbar disc disease. *Journal of Neurological Sciences*, 26 (2009) 292.
24. Lowry OH, Rosebrough NJ, Farr AL & Randall RJ, Protein Measurement with the Folin Phenol Reagent. *J. Biol. Chem*, 193 (1951) 265.
25. Spatafora C & Tringali C, Natural-derived polyphenols as potential anticancer agents. *Anticancer Agents Med Chem*, 12 (2012) 902.
26. Seddiki Y & DaSilva FM, Antioxidants properties of polyphenols and the potential use in improving male fertility; a review. *Biomed J Sci and Tech*, 1 (2017) 1.
27. Tangney C & Rasmussen HE, Polyphenols, inflammation and cardiovascular disease. *Curr Atheroscler Rep*, 15 (2013) 324.
28. Mansour SA & Mossa ATH, Oxidative damage, biochemical and histopathological alterations in rats exposed to chlorpyrifos and the antioxidant role of zinc. *Pesticide Biochemistry and Physiology*, 96 (2010) 14.
29. Uemitsu N, Inhalation pharmacokinetics of carbon tetrachloride in rats based on arterial blood: inhaled air concentration ratios. *Toxicology and Applied Pharmacology*, 83 (1986) 20.
30. Gowda S, Desai PB, Hull VV, Math AAK, Vernekar SN & Kulkarni SS, A review on laboratory liver function tests. *The Pan African Medical Journal*, 3 (2009) 10.
31. Ramaiah SK, A toxicologist guide to the diagnostic interpretation of hepatic biochemical parameters. *Food and Chemical Toxicology*, 45 (2007) 1551.
32. Rutherford A & Chung RT, Acute liver failure: mechanisms of hepatocyte injury and regeneration. *Thieme Medical Publishers*, 28 (2008) 167
33. LeSage GD, Benedetti A, Glaser S, Marucci L, Tretjak Z, Caligiuri A & Lasater J, Acute carbon tetrachloride feeding selectively damages large, but not small, cholangiocytes from normal rat liver. *Hepatology*, 29 (1999) 307.
34. Min K, Yoon WK, Kim SK & Kim BH, Immunosuppressive effect of silibinin in experimental autoimmune encephalomyelitis. *Arch Pharm Res*, 30 (2007). (10) 1265.
35. Comoglio A, Tomasi A, Malandrino S, Poli G & Albano E, Scavenging effect of silipide, a new silybin-phospholipid complex, on ethanol-derived free radicals. *Biochemical Pharmacology*, 50 (1995) 1313.
36. Li MK & Crawford JM The pathology of cholestasis. In *Seminars in Liver Disease*. *Thieme Medical Publishers*, 24 (2004) 21.
37. Dharnidharka VR, Kwon C & Stevens G, Serum cystatin C is superior to serum creatinine as a marker of kidney function: a meta-analysis. *American Journal of Kidney Diseases*, 40 (2002) 221.
38. Raj Kapoor B, Venugopal Y, Anbu J, Harikrishnan N, Gobinath M & Ravichandran V, Protective effect of *Phyllanthus polyphyllus* on acetaminophen induced hepatotoxicity in rats. *Pak J Pharm Sci*, 21 (2008). 57.

- 509 39. Palanivel MG, Raj Kapoor B, Kumar RS, Einstein JW, Kumar EP, Kumar MR, Kavitha K,
510 Kumar MP & Jayakar B, Hepatoprotective and antioxidant effect of *Pisonia aculeata* L.
511 against CCl₄- induced hepatic damage in rats. *Scientia Pharmaceutica*, 76 (2008) 203.
- 512 40. Belcastro AN, Arthur GD, Albisser TA & Raj DA, Heart, liver, and skeletal muscle
513 myeloperoxidase activity during exercise. *Journal of Applied Physiology*, 80 (1996) 1331.
- 514 41. Wang AN, Yi XW, Yu HF, Dong B & Qiao SY, Free radical scavenging activity of *Lactobacillus*
515 *fermentum* in vitro and its antioxidative effect on growing–finishing pigs. *Journal of Applied*
516 *Microbiology*, 107 (2009) 1140.
- 517 42. Kumar A, Tantry BA, Rahiman S & Gupta U, Comparative study of antimicrobial activity and
518 phytochemical analysis of methanolic and aqueous extracts of the fruit of *Emblca officinalis*
519 against pathogenic bacteria. *Journal of Traditional Chinese Medicine*, 31 (2011) 246.
- 520 43. Khan RA, Khan MR & Sahreen S, Evaluation of *Launaea procumbens* used in renal
521 disorders: a rat model. *Journal of Ethnopharmacology*, 128 (2010) 452.